Vol. 35 No. 1 January-March 2024



# An unexpected germ: atypical presentation of *Vagococcus fluvialis* pocket infection in a cardiac pacing device

*Un germen inesperado: presentación atípica de infección de bolsillo de dispositivo de estimulación cardiaca por Vagococcus fluvialis* 

Jorge Eduardo Marín-Velásquez,<sup>\*,‡</sup> Juanita Velásquez,<sup>\*,§</sup> Jorge Enrique Sotelo-Narváez,<sup>\*,‡</sup> Julián Miguel Aristizábal-Aristizábal,<sup>\*,‡</sup> Juan Carlos Díaz-Martínez,<sup>\*,‡</sup> Mauricio Duque-Ramírez<sup>¶</sup>

#### **Keywords:**

cardiac implantable electronic devices, complications, pocket infection, endocarditis, Vagococcus fluvialis.

#### Palabras clave:

dispositivos de estimulación eléctrica cardiaca implantables, complicaciones, infección de bolsillo, endocarditis, Vagococcus fluvialis.

#### ABSTRACT

Advances in cardiac implantable electronic devices (CIED) technology have enabled them to play a relevant role in heart disease. Although complications have decreased, CIED-related infection persists as one of the problems that has the greatest impact on the patient and the health system. Infections due to unusual germs generate additional morbidity and increased costs of care but can have a favorable course with early diagnosis and treatment. The case of a patient with clinical signs and symptoms of CIED pocket infection or endocarditis, is presented for the first time in the literature. Timely treatment allowed a favorable evolution. New diagnostic and therapeutic challenges come from the hand of more complex patients.

#### RESUMEN

CLINICAL CASE

doi: 10.35366/115001

El avance en la tecnología de los dispositivos de estimulación eléctrica cardiaca (DEEC) ha permitido que ocupen un papel relevante en enfermedades cardiacas. Aunque las complicaciones han disminuido, la infección relacionada con DEEC persiste como uno de los problemas que mayor impacto tienen para el paciente y el sistema de salud. Las infecciones por gérmenes inusuales generan morbilidad adicional y costos aumentados en la atención, pero pueden cursar con una evolución favorable con un diagnóstico y tratamiento tempranos. Se presenta por primera vez en la literatura, el caso de un paciente con signos y síntomas clínicos de infección de bolsillo de DEEC por Vagococcus fluvialis, sin infección sistémica ni endocarditis. El tratamiento oportuno permitió una evolución favorable. Nuevos retos diagnóstico y terapéuticos vienen de la mano de pacientes más complejos.

\* CES Cardiología, Clínica CES, Medellín Colombia.
‡ Cardiologist and Electrophysiologist, Universidad CES.
§ General Physician, Department of Cardiology.
¶ Coordinador de electrofisiología del Hospital San Vicente Fundación

Received: 11/22/2023 Accepted: 02/27/2024

#### INTRODUCTION

Advances in cardiac implantable electronic devices (CIED) technology have enabled them to play a relevant role in complex diseases such as heart failure or sudden arrhythmic death. Although complications have decreased, CIED-related infection persists as one of the problems that has the greatest impact on the patient and the health system.<sup>1</sup>

Antibiotic prophylaxis has consistently reduced infection rates<sup>2</sup> and is a settled

recommendation.<sup>3,4</sup> However, various series report current infection rates close to 1-2%. The causative agents are usually *Staphylococcus aureus* and *Staphylococcus epidermidis* (or another coagulase-negative). Other infectious microorganisms such as *Enterococcus*, *Streptococcus*, *Candida*, etc.<sup>4</sup> have also been reported. Atypical microorganisms, such as *Vagococcus fluvialis*, have a different clinical course, from slowly developing infections to rapidly progressive courses.<sup>5</sup>

How to cite: Marín-Velásquez JE, Velásquez J, Sotelo-Narváez JE, Aristizábal-Aristizábal JM, Díaz-Martínez JC, Duque-Ramírez M. An unexpected germ: atypical presentation of *Vagococcus fluvialis* pocket infection in a cardiac pacing device. Cardiovasc Metab Sci. 2024; 35 (1): 22-26. https://dx.doi.org/10.35366/115001

#### **CASE PRESENTATION**

An 84-year-old male patient with a history of type 2 diabetes mellitus, arterial hypertension, atrial fibrillation, and heart failure with reduced left ventricular ejection fraction (LVEF) (30%). Additionally, an atrioventricular block was documented, reason for which he has a cardioresynchronizer (CRTD) as a primary prevention strategy and treatment of heart failure.

After a trauma in the vicinity of the device implantation site, a larval picture of local inflammatory signs began that was intensifying and made him consult four months after the initial event. Significant edema, warmth, and redness in the device area are documented on initial evaluation. He had no fever or compromised general condition. The initial paraclinical tests included a normal blood count and CRP. A transesophageal echocardiography was performed, which showed a normal LVEF and ruled out endocarditis. Blood cultures were negative. A PET CT was performed that showed increased uptake, thickening of the walls of the generator pocket, a moderate amount of surrounding inflammatory fluid, and mediastinal lymphadenopathies (Figure 1).

Due to evidence suggestive of infection at the device implant site, he was taken to a CRTD explant with electrode extraction and temporary pacemaker implantation.

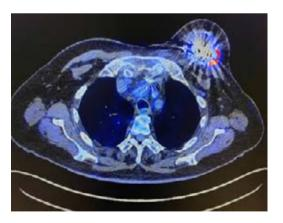

**Figure 1:** Positron emission tomography-computed tomography (PET-CT) scan: hyperenhancement in the pocket area, thickening of the generator pocket walls, moderate amount of inflammatory fluid around it, and mediastinal adenopathies.

During the procedure, abundant fibrotic but very friable tissue was observed that compromised the capsule and the underlying tissue, which was mostly resected and without evidence of purulent material coming out. Subsequently, manual extraction of electrodes is performed. Resected tissue and electrode tips are sent for microbiological analysis and pathology (*Figure 2*).

Immediately after withdrawal, empirical antibiotic therapy recommended by infectology with cefazolin and daptomycin is initiated, which is received for three days. The subsequent evolution of the patient is favorable. The final report of the electrode and tissue culture shows growth of *Vagococcus fluvialis (Figure 3)*, for which antibiotic therapy with ampicillinsulbactam was adjusted, which he received for an additional 11 days. At the end of the antibiotic cycle, a single-chamber pacemaker was implanted on the contralateral side, with antibiotic prophylaxis with vancomycin.

## DISCUSSION

Improvements in CIED technology have allowed their use in increasingly complex diseases and patients. Likewise, the longevity of the population and the higher prevalence of heart rhythm diseases in older patients explain the notable increase in implantation rates in various countries.<sup>6</sup> Concomitantly, the risks related to the procedure may increase given the profile of patients operated on: CIEDrelated infection has significant impacts on morbidity, mortality, and costs for the health system,<sup>7</sup> therefore it is important to perform an active search once the suspicion is made. Antibiotic prophylaxis has proven to be an indispensable resource to reduce the risk of infection. Several studies have evaluated the use of combined therapies and compared them with cephalosporins as an initial alternative. However, they have not consistently shown additional benefits: incremental therapy with vancomycin reduced the risk of infection by 23% (although not statistically significantly).<sup>8</sup>

Despite prophylaxis, infection rates between 1-4% continue to be reported in various series. In a recent study reported by the authors, the device infection rate was less than 1% in

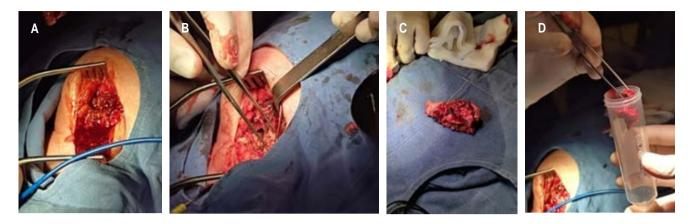

Figure 2: A-B) Fatty fibrotic tissue involving capsule and underlying tissue, absence of purulent material. C) Very friable tumor-like tissue, which is mostly resected. D) Sent for analysis, including electrode tip.

997 patients.<sup>9</sup> In addition, it is known that multiple factors can influence a higher risk of infection: diabetes, heart failure, previous anticoagulation, the presence of two or more electrodes, and the time of the procedure, among others.<sup>10</sup>

Related risk factors can be classified as patient-related, procedure-related, and devicerelated. Regarding the patient, chronic kidney disease, diabetes mellitus, chronic obstructive pulmonary disease, the use of corticosteroids, and a history of previous device infection are important. In those related to the procedure, postoperative hematoma and the use of anticoagulants are important. Moreover, in relation to the device, abdominal pockets, and epicardial leads, the use of a defibrillator (with or without resynchronization therapy) increases the risk.<sup>10,11</sup> The PADIT authors found significant risk factors for infection and created a score to predict that risk (prior procedures [P], age [A], depressed renal function [D], immunocompromised [I], and procedure type [T]). A score  $\geq$  7 poses a risk of hospitalization for infection  $\geq 3.4\%$ .<sup>12</sup>

The pathogens responsible for the infection are predominantly gram-positive (72.3%), with Staphylococcus aureus (31.6%) and coagulase-negative *Staphylococcus* (29.9%) being the most frequent.<sup>8</sup> Less frequent germs are *Corynebacterium species*, *Propionibacterium acnes*, *Gram-negative bacilli*, *Candida* spp, and non-tuberculous mycobacteria.

There are even unusual germs called atypical. A recent series found that they were responsible for 5.4% of device infections. Among the pathogens identified were Pantoea species, Kocuria species, Cutibacterium acnes, Corynebacterium tuberculostearicum, Corynebacterium striatum, Stenotrophomonas maltophilia, and Pseudozyma ahidis. They are recognized as pathogens when there are two positive blood cultures or tissue or electrode cultures with the growth of said microorganism.<sup>5</sup> Infection by such atypical germs usually evolves favorably and responds well to directed antibiotic treatment and removal of the device.

The case presented is, to our knowledge, the first reported case of CIED infection related to Vagococcus fluvialis. Vagococcus spp. is a gram-positive, catalase-negative, facultatively anaerobic coccus that comprises 14 species, of which only 2 cause infection in animals, including Vagococcus fluvialis. It is associated with infections in pigs, cattle, cats, and horses.<sup>13</sup> It was initially described by Hashimoto et al. in 1974, then in 1989, it was classified by Collins et al.,<sup>14</sup> but the first time it was reported in humans was in 1997 by Teixeira et al.,15 when it was isolated from the peritoneal fluid of a dialysis patient who had been bitten by a lamb. Subsequently, it has been reported in bone infections,<sup>16</sup> dental infections,<sup>17</sup> and in some cases of endocarditis.<sup>18</sup> Vagococcus fluvialis infections usually occur in skin, soft,

and osteoarticular tissues and more frequently in diabetic patients. In humans, it is difficult to identify their role as a pathogen because they are usually part of polymicrobial cultures.<sup>13</sup>

The evolution of the patient was very favorable after the extraction. Latent presentation, with few systemic inflammatory symptoms and scant inflammatory response in paraclinical tests, should guide the search for unusual germs. The clinical history, always valuable, shows how a trauma near the device implant site could be related to the development of the infection. Although common pathogens should always be sought out, we can sometimes find unusual culprits.

## CONCLUSIONS

Infection of the pocket of cardiac electrical stimulation devices is a known problem that increases the morbidity and mortality of patients, therefore it is essential to perform an active search once the suspicion is made. The diagnostic process not only involves sophisticated paraclinical tests, but also a clinical history that evaluates risk factors and circumstances that favor certain types of germs. Early, targeted treatment based on an interdisciplinary group favors the best outcomes.

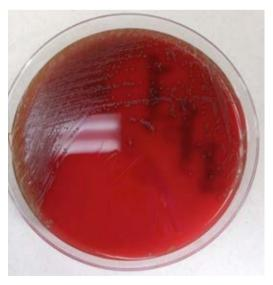

**Figure 3:** Colony formation of *Vagococcus fluvialis* on MacConkey agar.

# REFERENCES

- Wilkoff BL, Boriani G, Mittal S, Poole JE, Kennergren C, Corey GR et al. Impact of cardiac implantable electronic device infection: a clinical and economic analysis of the WRAP-IT trial. Circ Arrhythm Electrophysiol. 2020; 13 (5): e008280.
- De Oliveira JC, Martinelli M, Nishioka SA, Varejao T, Uipe D, Pedrosa AA et al. Efficacy of antibiotic prophylaxis before the implantation of pacemakers and cardioverter-defibrillators: results of a large, prospective, randomized, double-blinded, placebocontrolled trial. Circ Arrhythm Electrophysiol. 2009; 2 (1): 29-34.
- 3. Padfield GJ, Steinberg C, Bennett MT, Chakrabarti S, Deyell MW, Bashir J et al. Preventing cardiac implantable electronic device infections. Heart Rhythm. 2015; 12 (11): 2344-2356.
- 4. Longtin Y, Gervais P, Birnie DH, Wang J, Alings M, Philippon F et al. Impact of choice of prophylaxis on the microbiology of cardiac implantable electronic device infections: insights from the prevention of arrhythmia device infection trial (PADIT). Open Forum Infect Dis. 2021; 8 (11): ofab513.
- Kohli U, Hazra A, Shahab A, Beaser AD, Aziz ZA, Upadhyay GA et al. Atypical pathogens associated with cardiac implantable electronic device infections. Pacing Clin Electrophysiol. 2021; 44 (9): 1549-1561.
- 6. Glikson M, Nielsen JC, Kronborg MB, Michowitz Y, Auricchio A, Barbash IM et al. 2021 ESC Guidelines on cardiac pacing and cardiac resynchronization therapy. Eur Heart J. 2021; 42 (35): 3427-3520.
- 7. Sohail MR, Henrikson CA, Braid-Forbes MJ, Forbes KF, Lerner DJ. Mortality and cost associated with cardiovascular implantable electronic device infections. Arch Intern Med. 2011; 171 (20): 1821-1828.
- Krahn AD, Longtin Y, Philippon F, Birnie DH, Manlucu J, Angaran P et al. Prevention of arrhythmia device infection trial: the PADIT trial. J Am Coll Cardiol. 2018; 72 (24): 3098-3109.
- Gómez-Valencia AR, Aristizábal-Aristizábal J, Ocampo-Moreno D, Fernández-Turizo MJ, Galindo-Quintero MC, Vásquez-Trespalacios EM et al. Characterization of patients undergoing cardiac implantable electronic device implantation in a tertiary center: emphasis on complications. Cardiovasc Metab Sci. 2021; 32 (2): 72-81.
- Polyzos KA, Konstantelias AA, Falagas ME. Risk factors for cardiac implantable electronic device infection: a systematic review and meta-analysis. Europace. 2015; 17 (5): 767-777.
- 11. Rattanawong P, Kewcharoen J, Mekraksakit P, Mekritthikrai R, Prasitlumkum N, Vutthikraivit W et al. Device infections in implantable cardioverter defibrillators versus permanent pacemakers: a systematic review and meta-analysis. J Cardiovasc Electrophysiol. 2019; 30 (7): 1053-1065.
- Birnie DH, Wang J, Alings M, Philippon F, Parkash R, Manlucu J et al. Risk factors for infections involving cardiac implanted electronic devices. J Am Coll Cardiol. 2019; 74 (23): 2845-2854.
- 13. Racero L, Barberis C, Traglia G, Loza MS, Vay C, Almuzara M. Infections due to *Vagococcus* spp.

microbiological and clinical aspects and literature review. Enferm Infecc Microbiol Clin (Engl Ed). 2021; 39 (7): 335-339.

- 14. Collins MD, Ash C, Farrow JA, Wallbanks S, Williams AM. 16S ribosomal ribonucleic acid sequence analyses of lactococci and related taxa. Description of *Vagococcus fluvialis* gen. nov., sp. nov. J Appl Bacteriol. 1989; 67 (4): 453-460.
- Teixeira LM, Carvalho MG, Merquior VL, Steigerwalt AG, Brenner DJ, Facklam RR. Phenotypic and genotypic characterization of *Vagococcus fluvialis*, including strains isolated from human sources. J Clin Microbiol. 1997; 35 (11): 2778-2781.
- 16. Matsuo T, Mori N, Kawai F, Sakurai A, Toyoda M, Mikami Y et al. *Vagococcus fluvialis* as a causative pathogen of bloodstream and decubitus ulcer infection: Case report and systematic review of the literature. J Infect Chemother. 2021; 27 (2): 359-363.
- Schirrmeister JF, Liebenow AL, Pelz K, Wittmer A, Serr A, Hellwig E et al. New bacterial compositions in rootfilled teeth with periradicular lesions. J Endod. 2009; 35 (2): 169-174.

 Jadhav KP, Pai PG. A rare infective endocarditis caused by Vagococcus fluvialis. J Cardiol Cases. 2019; 20 (4): 129-131.

**Declaration of patient consent:** permission was requested from the patient to use his clinical history and images for academic purposes only. The patient's doubts were completely resolved, and the patient accepted and signed informed consent.

**Funding:** no financial support was received for this study.

**Conflict of interest:** the authors declare no conflict of interest.

Correspondence: Mauricio Duque-Ramírez E-mail: mauricioduquemd@gmail.com