

Hepatoprotective effect of the selective mineralocorticoid receptor antagonist, eplerenone against carbon tetrachloride-induced liver injury in rats

Ashraf Taye* and Ihab T. Abdel-Raheem**

* Departments of Pharmacology & Toxicology, Faculty of Pharmacy, Minia University, Egypt.

** Department of Pharmacology & Toxicology, Faculty of Pharmacy, Al-Azhar University, Assiut, Egypt.

ABSTRACT

Background. Eplerenone is a selective mineralocorticoid receptor (MR) antagonist, and its potential protective role in cardiovascular injury has been reported by several studies. However, whether and how this drug can ameliorate hepatic injury in rats is unknown. **Material and methods.** The present study was conducted to investigate effect of eplerenone against liver injury induced by carbon tetrachloride (CCl_4) in rats. The biochemical liver function tests and oxidative stress parameters including malondialdehyde (MDA), reactive oxygen species (ROS), in addition to the reduced glutathione (GSH) levels were evaluated. Moreover, serum tumor necrotic factors (TNF- α) level and histopathological changes were examined. **Results.** Our results show that pre-treatment with eplerenone (4 mg/kg per day for 4 weeks) revealed attenuation in serum activities of alanine aminotransferase (ALT), aspartate aminotransferase, (AST), alkaline phosphatase (ALP) and bilirubin levels that were enhanced by CCl_4 . Further, pre-treatment with eplerenone inhibited the elevated hepatic MDA content and restored hepatic GSH to its normal level. The enhanced hepatic ROS production in CCl_4 -treated group was markedly decreased by eplerenone administration. Eplerenone pre-treatment significantly attenuated the inflammatory responses caused by CCl_4 as evident by the decreased serum TNF- α level. Histopathological studies showed that eplerenone alleviated the liver damage and reduced the lesions caused by CCl_4 . **Conclusion.** Collectively, the present study provides a proof to hepatoprotective actions of eplerenone via reducing oxidative stress and inflammatory responses in CCl_4 -induced liver damage in rat model.

Key words. Eplerenone. Liver injury. Oxidative stress. TNF- α .

INTRODUCTION

Aldosterone is the main effector peptides of the renin-angiotensin-aldosterone system and is known to play an important role in the development of hepatic fibrosis and portal hypertension.¹⁻³ Aldosterone can promote tissue inflammation and fibrosis and plays a crucial role in cell proliferation and apoptosis.⁴⁻⁶ In addition, oxidative stress and pro-inflammatory cytokines play essential roles in the development of cholestatic liver injury.⁷ It has been reported that

induction of oxidative stress and mineralocorticoid receptor (MR)-dependent transcription of proinflammatory genes are some of the mechanisms account for the injurious effects of aldosterone.⁸⁻¹⁰ Accumulating evidences indicate that MR also mediates inflammation and fibrosis through the proinflammatory transcription factor NF- κ B activation in liver, heart, and glomerular mesangial cells.¹¹⁻¹³ Although several reports stated that angiotensin II type 1 receptor blockers and angiotensin-converting enzyme inhibitors have been reported to prevent the development of hepatic fibrosis in numerous animal^{14,15} and human,¹⁶⁻¹⁸ little is known regarding role of aldosterone antagonist in liver injury.

Additionally, the results arising from these studies have shown to be controversial.^{2,19,20} While one report demonstrated that spironolactone prevented pig serum-induced hepatic fibrosis in rats,² another study showed that spironolactone did not produce any anti-fibrotic effects during bile duct ligation-induced hepatic fibrosis.²⁰

Correspondence and reprint request: Ashraf Taye
Departments of Pharmacology & Toxicology
Faculty of Pharmacy
Minia University, Egypt
Tel.: +2011862-5727
E mail: Ashraf_taye70@yahoo.com

Manuscript received: September 09, 2011.
Manuscript accepted: November 02, 2011.

On the other hand, eplerenone has been shown to reveal a high specificity for MR.^{21,22} Several reports demonstrated the efficacy and safety of eplerenone in the treatment of hypertension.²³⁻²⁵ However, there is scanty information concerning both effect of eplerenone on liver injury and the mechanism (s) involved in this effect. The preventive action of CCl₄-induced liver damage has been widely used as an indicator of liver protective activity of drugs.²⁶ Therefore, the present study was undertaken to examine effect of eplerenone on liver injury induced by CCl₄ in rat model and underline its mechanism (s) in this setting.

MATERIAL AND METHODS

Drugs and chemicals

Eplerenone, Lucigenin, NADPH oxidase and SOD (Sigma-Aldrich, St. Louis, MO, USA); TNF- α kit (Koma Biotech. Inc., Korea); Carbon tetrachloride (BDH Chemicals, England). All other chemicals are of analytical grade.

Animals

Adult male Sprague-Dawley rats (150–180 g) were used throughout the experiments. Rats were fed a standard diet of commercial rat chow and tap water *ad libitum* and left to acclimatize to the environment for at least one week prior to inclusion in the experiments. Experiments were conducted in accordance with the guidelines for animal care of the United States Naval Medical Research Centre, Unit No. 3, Abbaseya, Cairo, Egypt.

The animals were divided into 4 groups each of 8 rats:

- Group 1. Rats of this group were injected with normal saline, intraperitoneally and served as a control.
- Group 2. Rats were treated with (4.0 mg/kg, orally) of eplerenone for 4 weeks.²⁷
- Group 3. Hepatotoxicity was induced in rats of this group by administration of CCl₄ (1 mL/kg ip; diluted 1:4 in olive oil; twice per week for 4 weeks).
- Group 4. Rats were pretreated with (4.0 mg/kg, orally, 4 week) of eplerenone 1 h before CCl₄ (1 mL/kg, ip) administration.

After 4 weeks, blood samples were collected via cardiac puncture from the rats under anesthesia.

Then the rats were sacrificed by decapitation and liver tissues were isolated. The blood samples were centrifuged at 5,000 g for 10 min, and serum samples were collected for biochemical tests. All liver tissues were immediately dissected out and immediately dipped into liquid nitrogen. Other liver tissues were fixed in 10% neutral buffered formalin for subsequent sectioning and mounting on microscope slides. The remaining liver tissue and serum samples were stored at -80 °C until studied for other parameters. Thereafter, the liver tissues were homogenized in 0.25 M sucrose, 10 mM Tris-HCl, 1 mM EDTA medium, pH 7.4, centrifuged at 10,000 g for 10 min and supernatants used for biochemical analysis. Total protein concentration was determined using a bicinchoninic acid (BCA) protein assay kit (Pierce Chemicals, USA).

Assessment of serum aminotransferases, alkaline phosphatase and bilirubin

Liver function tests in the serum such as AST, ALT were determined according to the method described by Reitman and Frankel.²⁸ Serum ALP was determined according to the method of Eaton RH²⁹ using colorimetric kit obtained from Diamond Co., Egypt. Total or direct serum bilirubin was determined spectrophotometrically according to the method of Merino, *et al.*³⁰ using kits purchased from Randox, Laboratory. Ltd., UK.

Determination of hepatic malondialdehyde and GSH levels

Lipid peroxidation was determined in liver homogenates as thiobarbituric acid reactive species (TBARS; sometimes referred to as MDA as a marker of oxidative stress according to the method described by Buege and Aust).³¹ Additionally, hepatic GSH was determined spectrophotometrically at 412 nm. Hepatic GSH values were expressed as nmol/mg protein.

Measurement of ROS production in liver homogenates

ROS production of liver homogenates were measured using lucigenin-enhanced chemiluminescence assay.³² Briefly, liver homogenates were resuspended (100 μ g protein/well) in modified HEPES buffer containing (mM) NaCl 140, KCl 5, MgCl₂ 0.8, CaCl₂ 1.8, Na₂HPO₄ 1, HEPES and 1% glucose, pH 7.4. Immediately before recording chemiluminescence, NADPH (final concentration 100 μ M) was added and dark-adapted lucigenin (5 μ M) was added via an auto-dispenser. Light emission was recorded using a

luminometer (Perkin-Elmer, Ltd.UK) and expressed as mean arbitrary light units/min over 20 min. Each experiment was performed in triplicate. To verify the specificity of chemiluminescence signals, some experiments using tissue homogenates were pre-incubated with superoxide dismutase (SOD, 200 U/mL) before measurement of chemiluminescence.

Determination of serum TNF- α level

Serum TNF- α level was assessed in this study using enzyme-linked immunosorbent assay (ELISA) using a microplate reader (Spectra III, Austria). Results are expressed as pmol/mL.

Histopathological examination

Parts of liver samples were kept in 10% buffered formaldehyde for histopathological examinations. Sections were cut on glass slides (4-6 μ m thick) and stained with hematoxylin and eosin (H & E) for routine histomorphology. The extent of liver damage was assessed.

Statistical analysis

All results are expressed as mean \pm SEM. Biochemical parameters of groups were compared by ANOVA for repeated measures followed by Bonferroni's test. P value < 0.05 was accepted as statistically significant. Statistical analysis was performed by Graph pad Prism, version 5.

RESULTS

Biochemical serum parameters (ALT, AST, ALP and bilirubin)

Biochemical results of serum ALT, AST, ALP, total and direct bilirubins are summarized in table 1.

Table 1. Biochemical results of serum ALT, AST, ALP, total and direct bilirubin in rats treated with CCl₄ in the presence or absence of eplerenone.

Group/parameters	ALT (IU/L)	AST (IU/L)	ALP (IU/L)	Total-bilirubin (μ mol/L)	Direct-bilirubin (μ mol/L)
Control	41 \pm 3.8	102 \pm 9	200 \pm 12	0.65 \pm 0.05	0.25 \pm 0.01
Eplerenone	50 \pm 4.3	115 \pm 10	222 \pm 15	0.74 \pm 0.01	0.30 \pm 0.02
CCl ₄	190 \pm 10**	320 \pm 22**	334 \pm 24**	2.10 \pm 0.09**	0.71 \pm 0.03 *
Eplerenone + CCl ₄	70 \pm 4.5*	150 \pm 8*	257 \pm 14*	0.92 \pm 0.04	0.35 \pm 0.01*

Each value represents the mean \pm SEM, (n = 7-9/group). Data comparison was performed using ANOVA followed by Bonferroni's test. *P < 0.05; **P < 0.01; compared with the initial value of control; *P < 0.05 compared with CCl₄ group as indicated.

As major criteria for liver dysfunction, serum ALT and AST, ALP total and direct bilirubin levels in the serum of rats treated with CCl₄ were found to be significantly higher than control. CCl₄ produced dramatic changes in these parameters. However, pre-treatment with eplerenone reduced these values significantly compared to that of the control group (Table 1).

Effects of eplerenone on oxidative stress biomarkers: MDA, GSH contents and ROS production in liver homogenates

The biochemical marker of oxidative stress; hepatic MDA contents were significantly increased following to CCl₄ treatment ($P < 0.05$) and pre-

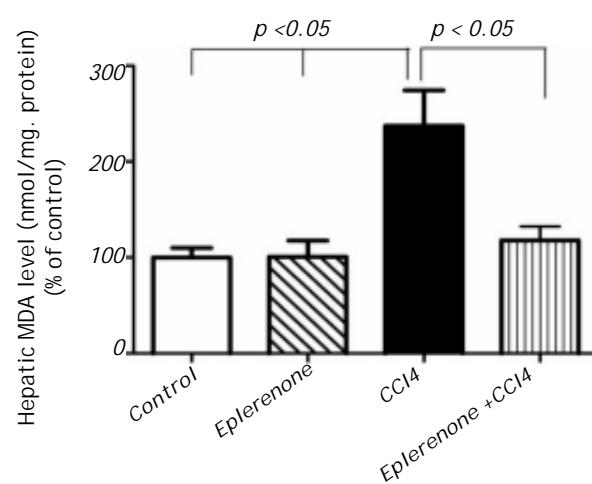

Figure 1. Hepatic MDA levels in the study groups: control and CCl₄-treated groups, in the absence or presence of eplerenone. Values of each bar represent the mean \pm SEM. The hepatic MDA contents were significantly increased following to CCl₄ treatment ($P < 0.05$) and pre-treatment of rats with eplerenone significantly ($P < 0.05$) decreased these levels to that of control, * $p < 0.05$ compared with control value.

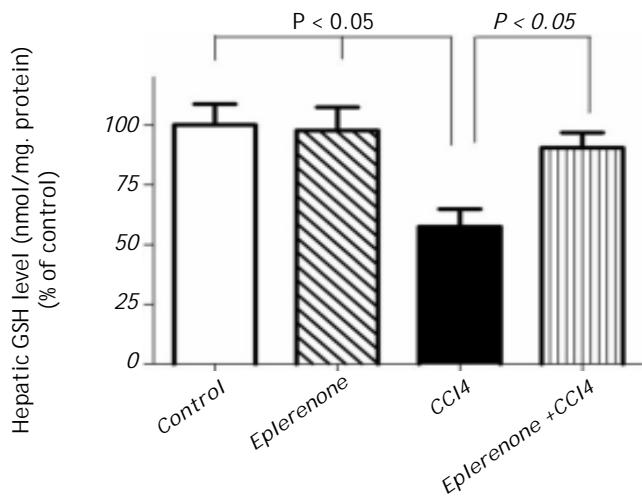

Figure 2. Hepatic GSH content determination: control and CCl4-treated groups, in the absence or presence of eplerenone. Values of each bar represent the mean \pm SEM. CCl4 showed a significant decrease in the hepatic GSH levels and eplerenone restored GSH almost to its control level restored GSH almost to its control level.

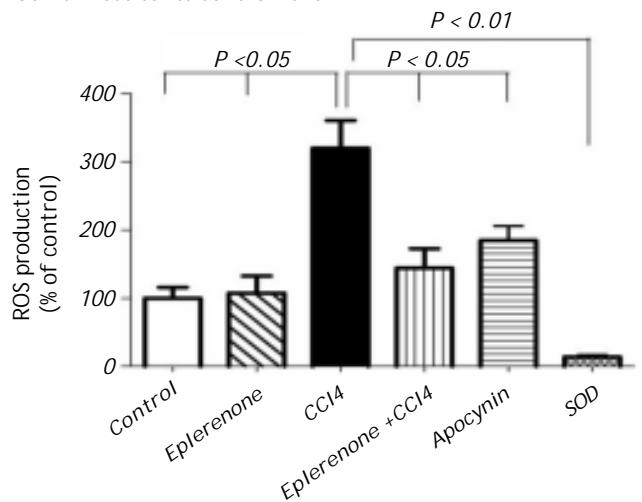

Figure 3. ROS production assessment: control and CCl4-treated groups, in the absence or presence of eplerenone. Values of each bar represent the mean \pm SEM. ROS production measured by lucigenin-enhanced chemiluminescence (5 μ M) and expressed as arbitrary light unit (percentage of control). ROS production was markedly increased following to CCl4 treatment and eplerenone as well as apocynin inhibited this enhanced ROS generation. In a separate experiment tissue homogenates were incubated with SOD (200 U/mL) for the indicated time, and the signal was completely inhibited. Values of each bar represent the mean \pm SEM. *P < 0.05; **P < 0.01 compared to control values.

treatment of rats with eplerenone markedly ($P < 0.05$) decreased these levels to that of control (Figure 1).

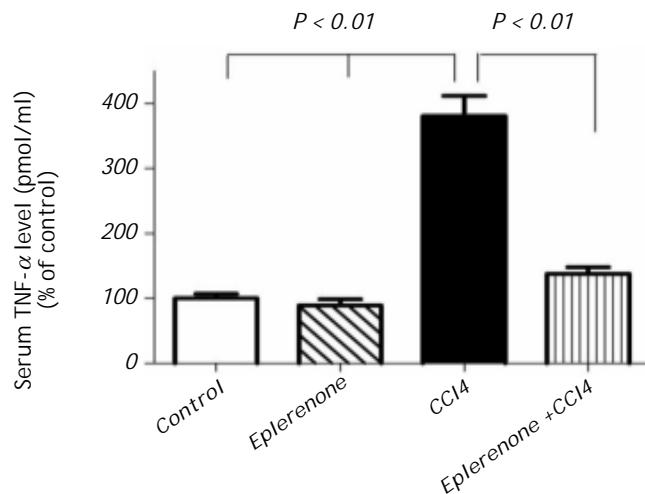

Figure 4. Determination of TNF- α level: CCl4 produced a significant increase in serum TNF- α level, while pretreatment with eplerenone inhibited this change. Values of each bar represent the mean \pm SEM, *P < 0.05; **P < 0.01 compared to control values.

In addition, CCl₄ showed a significant decrease in the hepatic GSH levels; however, eplerenone restored GSH almost to its control level (Figure 2).

Figure 3, this figure illustrates that eplerenone inhibited ROS production. ROS production was measured by the chemiluminescence enhanced by lucigenin (5 μ M) and was marked in liver homogenates of rats treated CCl₄. Additionally, apocynin as NADPH oxidase inhibitor, significantly inhibited ROS generation in CCl₄-induced liver injury nearly to the control level. To verify the specificity of the chemiluminescence signals enhanced by lucigenin, separate series of experiments using tissue homogenates were performed by incubation with SOD (200 U/mL) for the indicated time, and the signal was completely inhibited.

Estimation of serum TNF- α level

CCl₄ produced a significant increase in serum TNF- α level, while pretreatment with eplerenone inhibited this change (Figure 4).

Histopathological examination

Hematoxylin and eosin histological slides were evaluated by a blinded investigator and analyzed using a semi-quantitative score for inflammation. In control group, there were no pathological changes in healthy control livers which showed normal lobu-

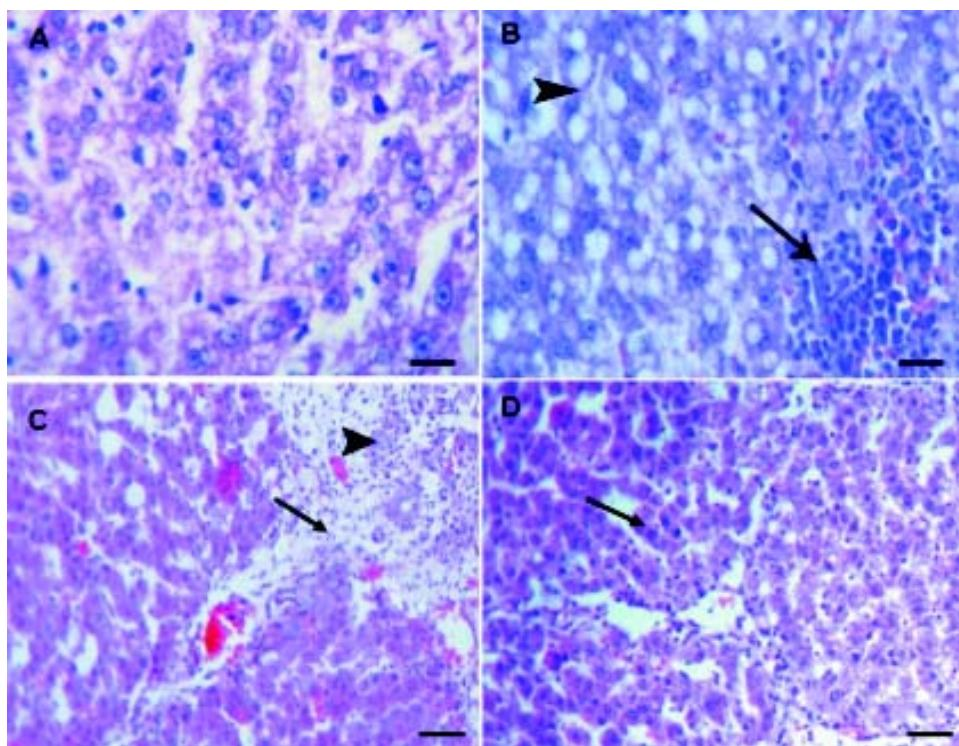

Figure 5. **A.** Liver of healthy control group showing normal lobular architecture with central vein and radiating hepatic cords. **B.** CCl₄ showing portal fibrosis (arrows), biliary hyperplasia (arrow-heads) and moderate mononuclear cell infiltration in the portal areas. **C.** Liver of CCl₄ showing diffuse fatty change (arrowheads) and mononuclear cell infiltration (arrow). **D.** The lesions in the liver of CCl₄ group pretreated with eplerenone were decreased except for congestion of some portal blood vessels, and few cells with vacuolated cytoplasm, original magnification $\times 300$; scale bar = 50 μ m.

lar architecture with central vein and radiating hepatic cords (Figure 5).

The histological examination of the liver showed distorted architecture with distorted central vein and multifocal areas of coagulative necrosis along the hepatic parenchyma in CCl₄-treated group. The lesions in the liver of CCl₄ group pre-treated with eplerenone were attenuated except for congestion of some portal blood vessels, and few cells with vacuolated cytoplasm.

DISCUSSION

CCl₄ has been widely used to induce experimental hepatic damage as it induces liver cell necrosis and apoptosis, and can be used to induce hepatic fibrosis or cirrhosis by its repetitive administration.³³ We verified the hepatotoxicity of CCl₄ by the increased serum aminotransferases and decreased albumin levels compared to that of the control group. Raised serum enzyme levels in CCl₄-injected rats can be attributed to the damaged hepatocyte structural integrity.³⁴ Here, we try to investigate the relevance of using the MR antagonist, eplerenone in hepatoprotection of CCl₄-induced liver injury and the underlying mechanism of this protection. Of interest, eplerenone administration not only restored the

serum aminotransferases to that of control levels but also the serum albumin level as well.

It is noteworthy that oxidative stress and lipid peroxidation mediated by oxygen free radicals has been implicated as a common link between chronic liver damage and hepatic fibrosis.³⁵ Reactive oxygen metabolites are shown to mediate microvascular disturbances by various chemical substances.³⁶

During the initial phase of CCl₄ toxicity following its administration, a large amount of CCl₄ is converted to trichloromethyl radical or other radicals, which in turn accelerate several metabolic pathways.³⁷ These radicals appear to affect the adjacent lipids in the tissues and induce lipid peroxidation.

Hepatocytes are well recognized as being continuously exposed to ROS in various liver diseases including cholestasis. Antioxidant molecules such as GSH and anti-oxidative enzymes such as SOD, and catalase, ordinarily provide hepatocytes with resistance to oxidative stresses.³⁸ In the present study, administration of CCl₄ resulted in marked elevation of oxidative stress markers as evident by increased lipid peroxidation product MDA, ROS production and reduction in antioxidant molecule contents such as GSH. These findings suggest that oxidative stress reactions might be an important contributing factor for the CCl₄-induced liver dysfunction. It is well established that oxidative stress and lipid per-

roxidation are involved in the pathogenesis of liver injury.³⁹

On the other hand, aldosterone can increase oxidative stress by both increasing ROS production and reducing ROS scavenging capacity of the cells.⁴⁰

A reduction in antioxidant capacity can also participate in the increase in oxidative stress induced by aldosterone since we have observed that eplerenone is able to increase glutathione levels in hypertensive rats, the most important systemic antioxidant agent.⁴¹ Interestingly, the current study revealed that eplerenone was able to normalize the elevated biochemical oxidative stress markers, ROS production and restore GSH normal level that plays an important role in the antioxidant defence mechanism in liver of CCl_4 -treated rats, suggesting antioxidant properties of eplerenone. Hence, the hepatoprotective effect of eplerenone appears to be due to the suppression of oxidative stress and lipid peroxidation.

Recently, it has been demonstrated that spironolactone decreased aldosterone-induced oxidative stress via activation NADPH oxidase enzyme as a major source of ROS thereby reducing cardio-vascular-renal damage.⁴² According to this concept, an eligible explanation to the inhibitory effect of eplerenone on ROS production may be, at least, owing to inhibition of NADPH oxidase enzyme. This assumption is evident by the ability of the NADPH oxidase inhibitor, apocynin to inhibit ROS generation -induced by CCl_4 in liver homogenates.

An increasing number of evidence indicates that activation of the MR has been implicated in mediating the inflammation observed in vessels, heart and renal cortex of rodent models of diabetes and hypertension.⁴³⁻⁴⁵ MR blockages reduced expression of pro-inflammatory and pro-thrombotic factors in adipose tissue and increased expression of adiponectin in heart and adipose tissue of obese, diabetic mice.⁴⁶ Moreover, administration of spironolactone attenuated TNF- α level in chronic constriction injury may be due to its anti-inflammatory properties.⁴⁷ Further, it has been reported that the central administration of spironolactone prevented the rise in TNF- α in the heart failure model.⁴⁸ Because TNF- α appears early in the cytokine cascade,⁴⁹ it has been suggested that other proinflammatory cytokines might also be reduced. Data from the present study support that concept we have shown that pretreatment with eplerenone to CCl_4 -induced liver injury group abrogated TNF- α level. This effect may be accounted for the anti-inflammatory properties of eplerenone. The present study demonstrates a potential role of MR blockage in attenuation of the inflamma-

tory process. This role is supported by the fact that the administration of MR antagonist reduced atherosclerotic lesion in different models of atherosclerosis.⁵⁰⁻⁵² This reduction in atherosclerotic process was accompanied by a reduction of inflammatory markers.^{51,52}

Noteworthy, the histopathological findings complemented the results of CCl_4 on the liver as evident by the hepatic necrosis, diffuse fatty changes, portal fibrosis and mononuclear cell infiltration. Such lesions were induced via the formation of free radicals, especially the ROS. Importantly, the damaging effects of CCl_4 were subsided and attenuated on pretreatment with eplerenone. Thus, anti-oxidative stress and anti-inflammatory properties of eplerenone appears to play a key role in the attenuation of inflammation, and then preserve the structural integrity of the hepatocellular membrane resulting in amelioration of liver enzyme functions such as aminotransferases and ALP.

CONCLUSION

In conclusion, the present study demonstrated a potential protective effect of MR antagonist, eplerenone in liver injury-induced by CCl_4 . The corresponding mechanisms of this protection may be mediated via anti- inflammatory and anti-oxidative stress properties of MR blockage by eplerenone. Thus, eplerenone might have promising beneficial anti-oxidative and anti-inflammatory effects thereby protecting against liver damage. Nevertheless, larger prospective clinical studies to determine the therapeutic effects of eplerenone in liver injury may be warranted.

ACKNOWLEDGMENT

We are grateful to Prof. Kawkaab A. Abd elaziz, Department of Pathology, Faculty of Veterinary Medicine, Cairo University for her kind help in performing histopathological studies and interpretation of the results.

REFERENCES

1. Struthers AD, MacDonald TM: Review of aldosterone- and angiotensin II-induced target organ damage and prevention. *Cardiovasc Res* 2004; 61: 663-70.
2. Fujisawa G, Muto S, Okada K, Kusano E, Ishibashi S. Mineralocorticoid receptor antagonist spironolactone prevents pig serum-induced hepatic fibrosis in rats. *Transl Res* 2006; 148: 149-56.
3. Zaini A, Pearce P, Funder JW. High-affinity aldosterone binding in rat liver—a re-evaluation. *Clin Exp Pharmacol Physiol* 1987; 14: 39-45.

4. Marney AM, Brown NJ. Aldosterone and end-organ damage. *Clin Sci (Lond)* 2007; 113: 267-78.
5. Mathew JT, Patni H, Chaudhary AN, Liang W, Gupta A, Chander PN, Ding G, et al. Aldosterone induces mesangial cell apoptosis both in vivo and in vitro. *Am J Physiol Renal Physiol* 2008; 295: F73-F81.
6. Ishizawa K, Izawa Y, Ito H, Miki C, Miyata K, Fujita Y, Kanematsu Y, et al. Aldosterone stimulates vascular smooth muscle cell proliferation via big mitogen-activated protein kinase 1 activation. *Hypertension* 2005; 46: 1046-52.
7. Lee BS, Kim NJ, Jeong HY, Lee HY, Kang DY, Noh SM: Changes in serum cytokine concentration: a morphological study of liver cirrhosis induced by common bile duct ligation in rats. *Korean J Intern Med* 2003; 18(1): 12-6.
8. Callera GE, Touyz RM, Tostes RC, Yogi A, He Y, Malkinson S, Schiffrin EL. Aldosterone activates vascular p38MAP kinase and NADPH oxidase via c-Src. *Hypertension* 2005; 45: 773-9.
9. Patni H, Mathew JT, Luan L, Franki N, Chander PN, Singhal PC. Aldosterone promotes proximal tubular cell apoptosis: role of oxidative stress. *Am J Physiol Renal Physiol* 2007; 293: F1065-F1071.
10. Nishiyama A, Kusaka T, Kitajima H. Role of aldosterone in oxidative stress and renal injury. *Yakugaku Zasshi* 2007; 127: 1331-7.
11. Li X, Meng Y, Wu P, Zhang Z, Yang X. Angiotensin II and Aldosterone stimulating NF-kappaB and AP-1 activation in hepatic fibrosis of rat. *Regul Pept* 2007; 138: 15-25.
12. Neves MF, Amiri F, Virdis A, Diep QN, Schiffrin EL. Role of aldosterone in angiotensin II-induced cardiac and aortic inflammation, fibrosis, and hypertrophy. *Can J Physiol Pharmacol* 2005; 83: 999-1006.
13. Vallon V, Wyatt AW, Klingel K, Huang DY, Hussain A, Bercthold S, Friedrich B, et al. SGK1-dependent cardiac CTGF formation and fibrosis following DOCA treatment. *J Mol Med (Berl)* 2006; 84: 396-404.
14. Ueki M, Koda M, Yamamoto S, Matsunaga Y, Murawaki Y. Preventive and therapeutic effects of angiotensin II type 1 receptor blocker on hepatic fibrosis induced by bile duct ligation in rats. *J Gastroenterol* 2006; 41: 996-1004.
15. Remuzzi G, Cattaneo D, Perico N. The aggravating mechanisms of aldosterone on kidney fibrosis. *J Am Soc Nephrol* 2008; 19: 1459-62.
16. Terui Y, Saito T, Watanabe H, Togashi H, Kawata S, Kamaida Y, Sakuta S. Effect of angiotensin receptor antagonist on liver fibrosis in early stages of chronic hepatitis C. *Hepatology* 2002; 36(4 Pt. 1): 1022.
17. Yokohama S, Yoneda M, Haneda M, Okamoto S, Okada M, Aso K, Hasegawa T, et al. Therapeutic efficacy of an angiotensin II receptor antagonist in patients with nonalcoholic steatohepatitis. *Hepatology* 2004; 40: 1222-5.
18. Ueki M, Koda M, Shimizu T, Mitsuta A, Yamamoto T, Murawaki Y. Effect of an angiotensin-II type-1 receptor blocker, candesartan on hepatic fibrosis in chronic hepatitis C: a prospective study. *Hepatogastroenterology* 2009; 56: 1100-4.
19. Oberti F, Rifflet H, Maiga MY, Pilette C, Gallois Y, Douay O, et al. Prevention of portal hypertension by propranolol and spironolactone in rats with bile duct ligation. *J Hepatol* 1997; 26: 167-73.
20. Oberti F, Pilette C, Rifflet H, Maiga MY, Moreau A, Gallois Y, Girault A, et al. Effects of simvastatin, pentoxifylline and spironolactone on hepatic fibrosis and portal hypertension in rats with bile duct ligation. *J Hepatol* 1997; 26: 1363-71.
21. White WB, Carr AA, Krause S, Jordan R, Roniker B, Oigman W. Assessment of the novel selective aldosterone blocker eplerenone using ambulatory and clinical blood pressure in patients with systemic hypertension. *Am J Cardiol* 2003; 92: 38-42.
22. Flack JM, Oparil S, Pratt JH, Roniker B, Garthwaite S, Kleinman JH, Yang Y, et al. Efficacy and tolerability of eplerenone and losartan in hypertensive black and white patients. *J Am Coll Cardiol* 2003; 41: 1148-55.
23. Nehme J, Mercier N, Labat C, Benetos A, Safar ME, Delcambre C, Lacolley P. Differences between cardiac and arterial fibrosis and stiffness in aldosterone-salt rats: effect of eplerenone. *J Renin Angiotensin Aldosterone Syst* 2006; 7: 31-9.
24. Rastogi S, Mishra S, Zaca V, Alesh I, Gupta RC, Goldstein S, Sabbah HN. Effect of long-term monotherapy with the aldosterone receptor blocker eplerenone on cytoskeletal proteins and matrix metalloproteinases in dogs with heart failure. *Cardiovasc Drugs Ther* 2007; 21: 415-22.
25. Nishioka T, Suzuki M, Onishi K, Takakura N, Inada H, Yoshida T, Hiroe M, et al. Eplerenone attenuates myocardial fibrosis in the angiotensin II-induced hypertensive mouse: involvement of tenascin-C induced by aldosterone-mediated inflammation. *J Cardiovasc Pharmacol* 2007; 49: 261-8.
26. Weber T, Dalen H, Andera L, Negre-Salvayre A, Auge N, Sticha M, Lloret A, et al. Mitochondria play a central role in apoptosis induced by alpha-tocopheryl succinate, an agent with antineoplastic activity: comparison with receptor-mediated pro-apoptotic signaling. *Biochemistry* 2003; 42: 4277-91.
27. Matono T, Koda M, Tokunaga S, Sugihara T, Ueki M, Murawaki Y. The effects of the selective mineralocorticoid receptor antagonist eplerenone on hepatic fibrosis induced by bile duct ligation in rat. *Int J Mol Med* 2010; 25: 875-82.
28. Reitman S, Frankel S. A colorimetric method for the determination of serum glutamic oxaloacetic and glutamic pyruvic transaminases. *Am J Clin Pathol* 1957; 28: 56-63.
29. Eaton RH. Plasma alkaline phosphatase assay: interconversion of results by two methods. *Clin Chem* 1977; 23: 2148-50.
30. Merino RA, Lalive J, Parga GL. Critical analysis of bilirubinemia and diagnostic value of direct bilirubin determination by the Malloy-Evelyn method. *Rev Med Chil* 1968; 96: 794-8.
31. Buege JA, Aust SD. Microsomal lipid peroxidation. *Methods Enzymol* 1978; 52: 302-10.
32. El-Sherbiny GA, Taye A, Abdel-Raheem IT. Role of ursodeoxycholic acid in prevention of hepatotoxicity caused by amoxicillin-clavulanic acid in rats. *Ann Hepatol* 2009; 8: 134-40.
33. Constandinou C, Henderson N, Iredale JP. Modeling liver fibrosis in rodents. *Methods Mol Med* 2005; 117: 237-50.
34. Xu Q, Shen YP, Xu AL. Cystic degeneration in liver injury induced by CCl4 in SD rats. *Zhongguo Zhong Yao Za Zhi* 2006; 31: 1880-1.
35. Di Sario A, Bendia E, Omenetti A, De Minicis S, Marzoni M, Kleemann HW, Candelaresi C, et al. Selective inhibition of ion transport mechanisms regulating intracellular pH reduces proliferation and induces apoptosis in cholangiocarcinoma cells. *Dig Liver Dis* 2007; 39: 60-9.
36. Granger DN, Hollwarth ME, Parks DA. Ischemia-reperfusion injury. role of oxygen-derived free radicals. *Acta Physiol Scand Suppl* 1986; 548: 47-63.
37. Stoyanovsky DA, Cederbaum AI. Metabolism of carbon tetrachloride to trichloromethyl radical: An ESR and HPLC-EC study. *Chem Res Toxicol* 1999; 12: 730-6.
38. Li X, Liu Y, Song L, Liu J. Responses of antioxidant systems in the hepatocytes of common carp (Cyprinus

carpio L.) to the toxicity of microcystin-LR. *Toxicon* 2003; 42: 85-9.

39. Alptekin N, Mehmetcik G, Uysal M, Aykac-toker G. Evidence for oxidative stress in the hepatic mitochondria of bile duct ligated rats. *Pharmacol Res* 1997; 36 (3): 243-7.

40. Li X, Meng Y, Yang XS, Wu PS, Zhang ZS. Aldosterone stimulating PDGF-B expression in HSC via activation of EGR-1. *Zhonghua Gan Zang Bing Za Zhi* 2005; 13: 567-70.

41. Sanz-Rosa D, Oubina MP, Cediel E, De las Heras N, Aragoncillo P, Balfagon G, Cachofeiro V, et al. Eplerenone reduces oxidative stress and enhances eNOS in SHR: vascular functional and structural consequences. *Antioxid Redox Signal* 2005; 7(9-10): 1294-301.

42. Park YM, Lim BH, Touyz RM, Park JB. Expression of NAD(P)H oxidase subunits and their contribution to cardiovascular damage in aldosterone/salt-induced hypertensive rat. *J Korean Med Sci* 2008; 23: 1039-45.

43. Rocha R, Stier CT Jr., Kifor I, Ochoa-Maya MR, Rennke HG, Williams GH, Adler GK. Aldosterone. a mediator of myocardial necrosis and renal arteriopathy. *Endocrinology* 2000; 141: 3871-8.

44. Pitt B, Zannad F, Remme WJ, Cody R, Castaigne A, Perez A, Palensky J, et al. The effect of spironolactone on morbidity and mortality in patients with severe heart failure. Randomized Aldactone Evaluation Study Investigators. *N Engl J Med* 1999; 341: 709-17.

45. Pitt B, Reichek N, Willenbrock R, Zannad F, Phillips RA, Roniker B, Kleiman J, et al. Effects of eplerenone, enalapril, and eplerenone/enalapril in patients with essential hypertension and left ventricular hypertrophy: the 4E-left ventricular hypertrophy study. *Circulation* 2003; 108: 1831-8.

46. Guo C, Ricchiti V, Lian BQ, Yao TM, Coutinho P, Romero JR, et al. Mineralocorticoid receptor blockade reverses obesity-related changes in expression of adiponectin, peroxisome proliferator-activated receptor-gamma, and proinflammatory adipokines. *Circulation* 2008; 117: 2253-61.

47. Jaggi AS, Singh N. Differential effect of spironolactone in chronic constriction injury and vincristine-induced neuropathic pain in rats. *Eur J Pharmacol* 2010; 648: 102-9.

48. Francis J, Weiss RM, Johnson AK, Felder RB. Central mineralocorticoid receptor blockade decreases plasma TNF-alpha after coronary artery ligation in rats. *Am J Physiol Regul Integr Comp Physiol* 2003; 284: R328-R335.

49. Chrousos GP. The stress response and immune function: clinical implications. The 1999 Novera H. Spector Lecture. *Ann NY Acad Sci* 2000; 38: 917-67.

50. Rajagopalan S, Duquaine D, King S, Pitt B, Patel P. Mineralocorticoid receptor antagonism in experimental atherosclerosis. *Circulation* 2002; 105: 2212-6.

51. Takai S, Jin D, Muramatsu M, Kirimura K, Sakonjo H, Miyazaki M. Eplerenone inhibits atherosclerosis in nonhuman primates. *Hypertension* 2005; 46: 1135-9.

52. Suzuki J, Iwai M, Mogi M, Oshita A, Yoshii T, Higaki J, Horiechi M. Eplerenone with valsartan effectively reduces atherosclerotic lesion by attenuation of oxidative stress and inflammation. *Arterioscler Thromb Vasc Biol* 2006; 26: 917-21.