

Electrocardiographic analysis of V1-V4 leads in infarction by proximal right coronary artery occlusion

*Análisis electrocardiográfico de derivaciones V1-V4 en infarto
por oclusión de la arteria coronaria derecha proximal*

Jorge Andrés Félix-Bulman,* José Eduardo Amador-Mena,** Enrico Macías-Garrido**

Key words:

Infarct,
electrocardiogram,
elevation, vector.

Palabras clave:

Infarto,
electrocardiograma,
elevación, vector.

ABSTRACT

Introduction: In some cases, ST segment elevation in right precordial leads in conjunction with inferior leads can be originated by an obstruction of the right coronary artery in its proximal portion, generating an inferior myocardial infarction which involves the right ventricle. **Case presentation:** We present the case of a 57-year-old male, which presents symptoms of acute coronary syndrome. The electrocardiogram shows subepicardial injury in antero-septal leads (V1-V3) and elevation of ST segment in inferior leads (DIII, AVF). A coronariography is performed finding a complete obstruction of right coronary artery in the proximal portion, left coronary artery without lesions. **Analysis:** In right ventricular infarction or antero-septal infarction, the ST segment vector always has a posterior- anterior direction in horizontal plane, the direction of this vector will produce an elevation of ST segment in leads V1 to V3 (even V4). **Conclusion:** It is necessary to do a correct analysis of the electrocardiogram for understanding the mentioned changes and to not assume that the electrocardiographic manifestations are a consequence of multivessel disease.

RESUMEN

Introducción: En algunos casos, la elevación del segmento ST en derivaciones precordiales derechas en conjunción con derivaciones inferiores, puede originarse por una obstrucción de la arteria coronaria derecha en su porción proximal, generando así un infarto de miocardio inferior que involucra al ventrículo derecho. **Presentación del caso:** Presentamos el caso de un paciente varón de 57 años, que presenta síntomas de síndrome coronario agudo, el electrocardiograma muestra lesión subepicárdica en derivaciones antero-septales (V1-V3) y elevación del segmento ST en derivaciones inferiores (DIII, AVF). Una coronariografía se realiza encontrando una obstrucción completa de la arteria coronaria derecha en la porción proximal, arteria coronaria izquierda sin lesiones. **Análisis:** En el infarto ventricular derecho o infarto antero-septal, el vector del segmento ST siempre tiene una dirección posterior-anterior en el plano horizontal, la dirección de este vector producirá una elevación del segmento ST en las derivaciones V1 a V3 (incluso V4). **Conclusión:** Es necesario hacer un análisis correcto del electrocardiograma para comprender los cambios mencionados y no asumir que las manifestaciones electrocardiográficas son consecuencia de la enfermedad multivascular.

* Resident of internal
medicine, La Salle
University.

** Interventional
cardiologist.

Angeles Pedregal
Hospital.

Received:
06/06/2017

Accepted:
25/08/2017

INTRODUCTION

The electrocardiogram is a simple and widely available method that provides a good correlation between ST segment elevation at a given location and the artery responsible for the acute ischemic episode.

The simultaneous elevation of the ST segment in the right and lower precordial

leads is generally attributed to the presence of multivessel disease that causes extensive myocardial ischemia.¹

Uncommonly, ST segment elevation in right precordial leads corresponds to proximal occlusion of the right coronary artery, that is to say, a lower infarct with extension to the right ventricle.^{1,2}

The involvement of the right ventricular free wall occurs in a variable proportion

(19-43%) of patients with evidence of lower or posteroinferior myocardial infarction.² Blanke and et al.³ performed an analysis of patients who presented ST segment elevation myocardial infarction caused by occlusion of the proximal right coronary artery, documenting a presentation frequency with ST segment elevation in precordial V1 lead of 5%; V2 and V3 15%; and V4 with 8%.

The aim of our study is to present a case in which the proximal right coronary artery is responsible for rare electrocardiographic changes in right precordial leads.

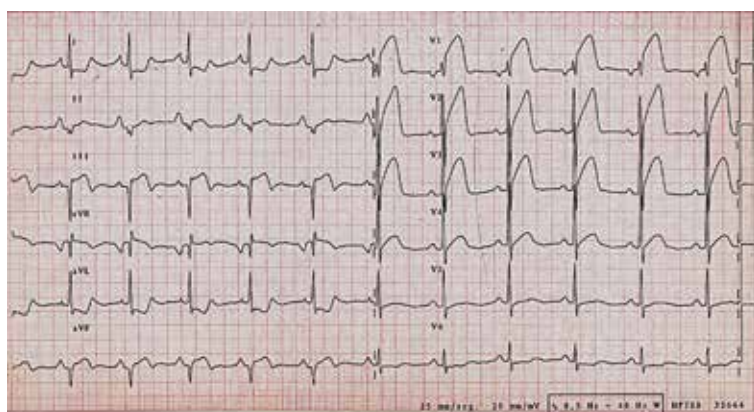

Figure 1. Electrocardiogram with electrical axis of QRS at -35° , subepicardial lesion in the anteroseptal (V1-V3) leads, subendocardial lesion in I and aVL, subepicardial lesion in inferior leads (III, aVF).

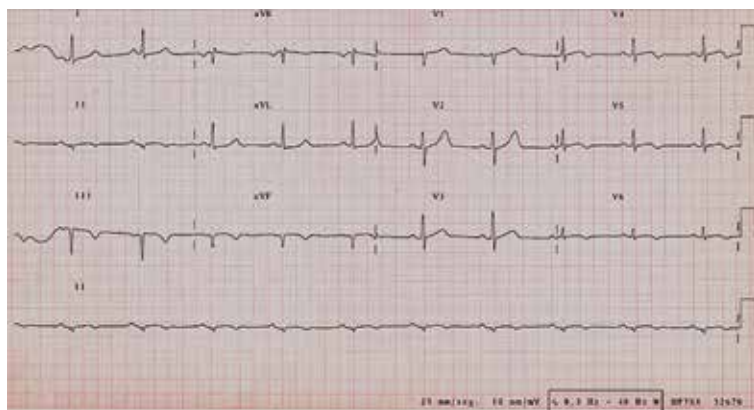

Figure 2. Electrocardiogram after coronary angioplasty of the right coronary artery showing QS complexes in leads III and aVF and ST segment normalization in V1-V3 leads.

DESCRIPTION OF THE CASE

This is a 57-year-old male patient who presented a clinical picture of acute coronary ischemic syndrome of 2 hours of evolution, in Killip-Kimball II functional class. The electrocardiogram showed a ST-segment elevation of up to 4mV in leads V1- V3, DII, DIII and aVF, and subendocardial lesion in I and aVL (*Figures 1, 2 and 3*). Transthoracic echocardiogram with severe hypokinesia of the anteroseptal and inferior wall. The patient underwent primary percutaneous transluminal coronary angioplasty, where the left coronary artery, circumflex and anterior descending artery were observed without stenosis (*Figure 4*), right coronary artery ectatic and 100% occluded at the proximal third (*Figure 5*).

Balloon angioplasty and placement of overlapping (4.0 × 24 mm, 4.0 × 20 mm, 4.5 × 16.0 mm) Everolimus (Promus Element Plus®, Boston Scientific, USA) releasing stents were performed with successful angiographic results (*Figure 6*).

DISCUSSION

Elevation of the ST Segment in the anterior leads is typically attributed to an anterior descending artery obstruction, while elevation of the ST segment in the lower leads, mainly in DIII, is due to obstruction of the Right coronary artery. The concomitant elevation of the ST Segment in the leads on the anterior and inferior surfaces is attributed to an obstruction of the right coronary artery in its proximal portion and, therefore, is associated with an infarct of the right ventricle. If the ST segment elevation on the lower face is higher in IBD, the affected vessel is likely to be the circumflex artery.⁴

In some cases, right ventricular infarction coexists with a lower or postero-inferior infarct of the left ventricle. This phenomenon can be explained anatomically by the fact that this occurs in patients with a dominant right coronary circulation, in which the inferior part of the left ventricle and the basal part of the interventricular septum are irrigated by this artery.^{5,6}

When proximal obstruction of a dominant right coronary artery occurs, ST segment

elevation in right precordial leads usually follows a decreasing pattern, being more noticeable in V1 and lower in V3-V4. The electrocardiographic evolution in case of infarction shows in these patients an appearance of Q waves in lower leads and a normalization of the ST segment in the previous leads.

The above mentioned electrocardiographic changes can be understood when the Grant method is used for the analysis of the electrocardiogram, starting from the premise that the ST segment can also be represented by

a vector and is constituted by several vectors of smaller magnitude.

Since the vectors can have a wide variety of directions, the electric axis must be analyzed in both the frontal and the horizontal (transverse) plane, in order to obtain an electric space axis, the heart is a three-dimensional structure and the electric forces are also directed in three dimensions.

Normal values are considered for the electrical axis of the QRS complex in the frontal plane of -30° to $+90^{\circ}$ and in the horizontal plane of 0° to -60° . Under normal conditions the

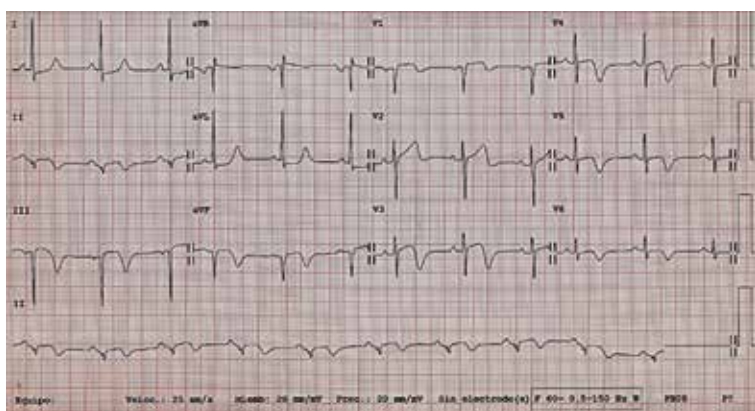

Figure 3. Electrocardiogram at 72 hours of patient admission in which QS complexes and inversion of the T wave in leads III and aVF and waves of subepicardial ischemia of V3-V6 are observed.

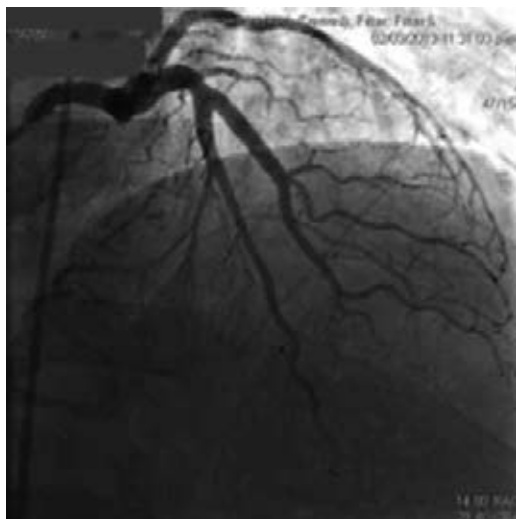

Figure 4. Left coronary artery angiography, without significant stenosis.



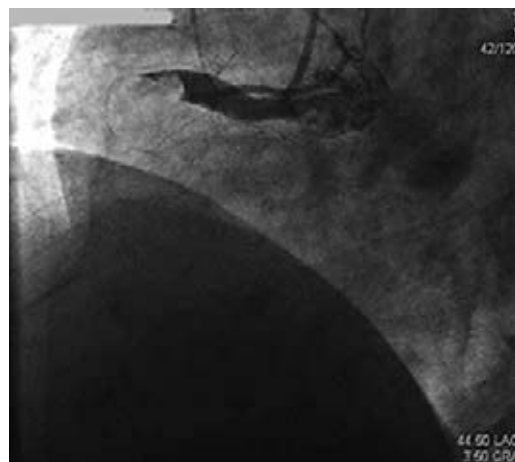

Figure 5. Angiographic image of the right coronary artery with total thrombotic obstruction in its proximal portion.

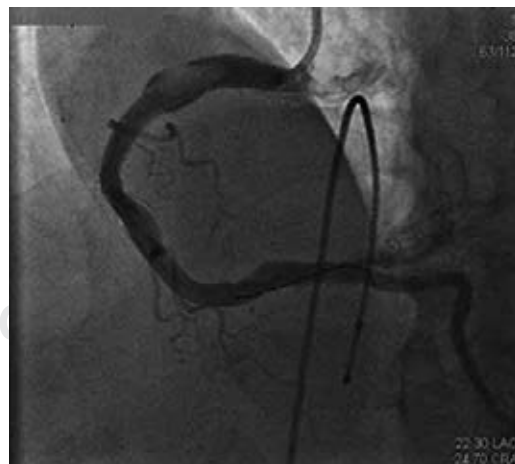

Figure 6. Right coronary artery after angioplasty and stent placement.

magnitude of the ST segment average vector is small and its direction is relatively parallel to the vectors of the QRS complex (Figures 7 and 8).⁷

When it is considered that the right ventricle is an anterior structure in the anatomical plane, it is easy to understand how an infarct that affects it can manifest characteristics of anteroseptal infarction of the left ventricle in the electrocardiogram.⁸

These electrocardiographic changes can also be favored because in the right ventricular infarction a progressive dilatation of the cavity can occur, which generates an electric rotation of this one in the horizontal plane, causing



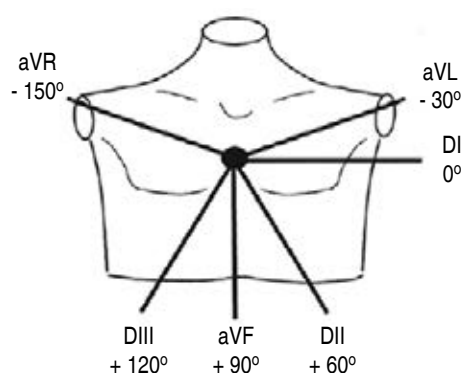

Adapted from: Pozas G. The grant method. Magazine AVANCES. 2012; 27 (9): 18-22. [figure].

Figure 7. Anatomical diagram that exemplifies the frontal plane of the thorax with the derivations and their corresponding degrees.



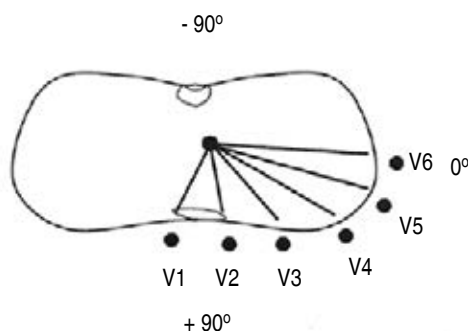

Adapted from: Pozas G. The grant method. Magazine AVANCES. 2012; 27 (9): 18-22. [Figure].

Figure 8. Anatomical diagram that exemplifies the transverse plane of the thorax with the precordial leads and their corresponding degrees.

the leads V1 to V4 to register the electrical phenomena of the right ventricle.⁹

The mean ST segment vector has a lower, right and anterior direction when there is an infarct of the right ventricle and a superior direction, to the left and anterior when there is an anteroseptal infarct. It is necessary to emphasize that the ST segment vector always has an anterior direction in both types of infarction.

The mean ST segment vector is generally -30° to -90° counterclockwise in the frontal plane and 10° to 70° in the previous direction when there is an anteroseptal left ventricular infarction, but is higher than $+90^\circ$ towards left and is directed from 10° to 40° anteriorly, when there is an infarct of the right ventricle associated with a lower left ventricle infarction (Figures 9 and 10), this results in a depression



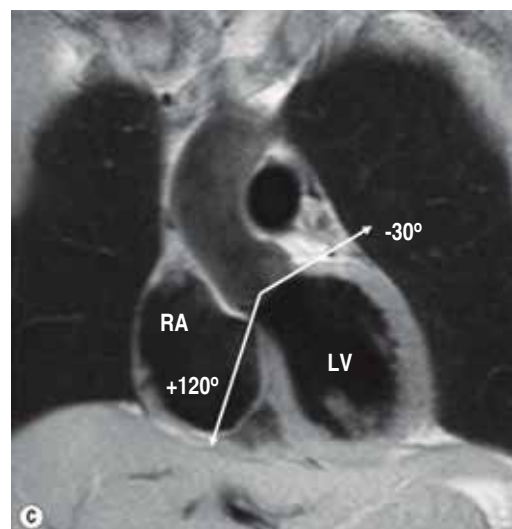

RA = Right atrium, LV = Left ventricle. Adapted from: Hans J. Cardiac anatomy and imaging techniques. 2016; [Figure]. Retrieved from www.radiologykey.com

Figure 9. Front view of the chest. The right and bottom arrow represents the mean ST segment vector when a right ventricular infarction is present plus an infarct of the left ventricle. The further to the right this vector is directed, the higher the possibility that the right ventricle is affected. This vector is responsible for the ST depression in DI. The arrow in the left-hand direction represents the ST segment vector when anteroseptal infarction of the left ventricle is present, which usually has a direction of -30° to -90° .



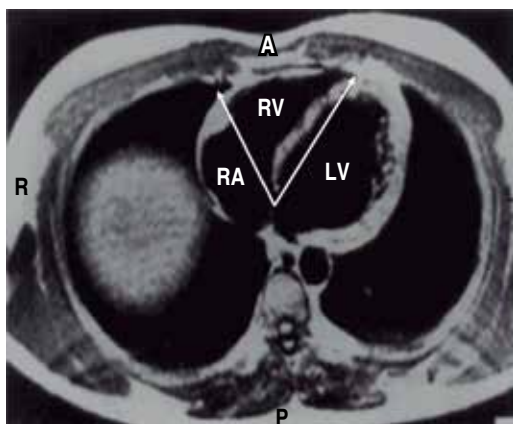

RV = Right ventricle, RA = Right atrium, LV = Left ventricle. Adapted from: Hurst J. Comments about the electrocardiographic signs of right ventricular infarction. *Clin Cardiol*. 1998; 21: 289-291. [Image].

Figure 10. Computed tomography image shows that the right ventricle is located in the anterior part. The arrow with anterior and right direction represents the ST Segment vector in case of right ventricular infarction, this results in an elevation of the ST Segment in leads V1-V3 and even V4. The arrow in the left-hand direction and in the same way as in the previous example represents the mean vector of the ST Segment produced by an antero-septal infarct, note that it will also produce an elevation of the ST Segment in leads V1-V3 and even V4.

of the ST segment in DI. The postero-anterior direction of the ST segment spatial vector will produce an anterior ST segment elevation from V1 to V3 (even up to V4).¹⁰

The right ventricle has some protection against ischemia because of its thin wall with a smaller ventricular mass and a smaller workload. In addition, the right ventricle has a large number of collateral vessels, usually originated in the descending conal arteries, with a greater collateral flow from left to right than in the reverse direction.

However, in view of higher oxygen demands, hypertrophy of the right ventricle increases the risk of heart attack, despite the presence of collateral circulation.¹¹

Regarding the prognosis of these patients, in 2013, the group of Sadanandan and cols. evaluated the significance of combined anterior and inferior ST-segment elevation on the initial electrocardiogram in patients with

myocardial infarction and correlated it with the function of the left ventricle and the extent of the infarction. The electrocardiograms were analyzed on the admission of 2,996 patients with acute myocardial infarction belonging to the GUSTO-I angiographic substudy and the GUSTO-IIb angioplasty substudy, who underwent immediate angiography. A total of 1,046 patients with anterior ST-Segment elevation (≥ 2 V1-V4 leads) were identified and divided into 3 groups: group 1, anterior plus inferior ST segment elevation (≥ 2 leads in DII, DIII, aVF, $n = 179$); group 2, isolated anterior ST elevation or depression of the ST segment (≤ 2 leads in DII, DIII, aVF, $n = 447$); group 3, anterior ST elevation plus superior ST elevation (ST segment depression in ≥ 2 of leads II, III, aVF, $n = 420$). Cardiac risk factors, myocardial infarction, angioplasty or prior coronary bypass, Killip score and thrombolytic therapy allocation did not differ between the 3 groups. Patients in group 1 had the highest number of leads with ST segment elevation compared to groups 2 and 3. Despite having a higher number of leads with ST segment elevation, patients in group 1 had a lower peak CPK level and less left ventricular dysfunction. From the above data, it can be concluded that the size of the infarct and left ventricular dysfunction in patients with anterior ST elevation is directly related to the direction of the deviation of the ST Segment in leads DII, DIII, aVF; least with inferior ST elevation, intermediate if there is no ST deviation and maximal with inferior ST depression.¹²

CONCLUSION

Electrocardiographic alterations in the antero-septal and inferior leads can be explained by damage to the right ventricle; however, the presence of a very prominent posterior descending artery could explain the left ventricle damage mechanism, which would explain the deviation to the left of the QRS axis on the electrocardiogram. This particular case becomes interesting because of the aforementioned left ventricular affection, without evidence of angiographic lesions of the left coronary artery.

It is necessary to perform an adequate vector analysis of the electrocardiogram in

order to understand the changes observed in the case presented, and also to not assume from the first instance that the electrocardiographic manifestations are a consequence of multiple vessel disease.

When acute myocardial infarction is accompanied by ST-segment elevation in precordial leads, right ventricular damage should be considered and confirmed by the use of other invasive and non-invasive methods to establish adequate therapy and optimize patient prognosis.

REFERENCES

1. Carnicer J. Síndromes coronarios agudos con elevación simultánea del segmento ST en derivaciones inferiores y precordiales. *Med Intensiva*. 2006; 30 (4): 143-148.
2. Geft I, Shah P, Rodríguez L, Hulse S, Maddahi J, Berman DS et al. ST elevations in leads V1 to V5 may be caused by right coronary artery occlusion and acute right ventricular infarction. *Am J Cardiol*. 1984; 53 (8): 991-996.
3. Serge S, Crawford M. Advanced 12-lead electrocardiography. *Cardiol Clin*. 2006; 24: 343-365.
4. Domínguez PL, Arias MA, Rodríguez PL. En cardiopatía isquémica: ¿es la elevación del segmento ST en cara anterior sinónimo de infarto agudo de miocardio anterior de ventrículo izquierdo? *Rev Clin Esp*. 2010; 210: 92-93.
5. Muhammad KI, Kapadia SR. Anterior ST-segment elevation with right coronary artery occlusion: a unique case of isolated right ventricular infarction. *Angiology*. 2008; 59 (5): 622-624.
6. Porter A, Herz I, Strasberg B. Isolated right ventricular infarction presenting as anterior wall myocardial infarction on electrocardiography. *Clin Cardiol*. 1997; 20: 971-973.
7. Pozas GG, Valdés GR, Ibarra CS. El método de Grant. *Revista AVANCES*. 2012; 27 (9): 18-22.
8. Sidhu M, Aggarwal K, Fay W. Acute isolated right ventricular myocardial infarction masquerading as acute anterior myocardial infarction. *BMJ Case Rep*. 2014; 014; 2014: bcr2012008087.
9. Robalino B, Whitlow P, Underwood D, Salcedo E. Electrocardiographic manifestations of right ventricular infarction. *Am Heart J*. 1989; 118: 138-144.
10. Hurst J. Comments about the electrocardiographic signs of right ventricular infarction. *Clin Cardiol*. 1998; 21: 289-291.
11. Carroll R, Sharma N, Butt A, Hussain K. Unusual electrocardiographic presentation of an isolated right ventricular myocardial infarction secondary to thrombotic occlusion of a non-dominant right coronary artery a case report and brief review of literature. *Angiology*. 2003; 54 (1): 119-124.
12. Sadanandan S, Hochman JS, Kolodziej A, Criger DA, Ross A, Selvester R et al. Clinical and angiographic characteristics of patients with combined anterior and inferior ST-segment elevation on the initial electrocardiogram during acute myocardial infarction. *Am Heart J*. 2003; 146 (4): 653-661.

Correspondence to:

Jorge Andrés Félix-Bulman

Torres Adalid Num. 913-1,
Col. Del Valle,
Del. Benito Juárez, 03100, Mexico City
Tel: (55) 68115386
E-mail: jaf84@hotmail.com

www.medigraphic.org.mx