



Cardiac rupture during dobutamine stress echocardiography as stratification after acute myocardial infarction

Ruptura cardíaca durante ecocardiograma de estrés con dobutamina como estratificación posterior a infarto agudo al miocardio

Josué Alejandro Silva Ortiz,* Miguel Ángel Mendoza Romo Ramírez†

Keywords:

Cardiac rupture, dobutamine stress echocardiogram, acute myocardial infarction.

Palabras clave:

Ruptura cardíaca, ecocardiograma estrés con dobutamina, infarto agudo al miocardio.

ABSTRACT

Dobutamine stress echocardiography is widely used in stratification after an acute myocardial infarction. Complications that can be life threatening have been reported, ventricular arrhythmias being the most frequent. Cardiac rupture is a rare but fatal complication. We report the case of a 68-year-old male with an inferior infarction without a reperfusion strategy, who underwent a dobutamine stress echocardiogram 6 days after the infarction. During the initial recovery, the patient presented cardiac rupture due to the presence of a pericardial effusion with a hematic appearance and electro-mechanical dissociation. Emergency pericardiocentesis was performed, eventually the patient died. Recent inferior infarction and a dyskinetic zone have been reported in the literature as high-risk characteristics to present. Proper selection of the patient, a baseline echocardiogram without risk characteristics for rupture, and the time to perform the study after the infarction can reduce the incidence of this complication.

RESUMEN

El ecocardiograma de estrés con dobutamina es ampliamente utilizado en la estratificación posterior a un infarto agudo al miocardio. Se han reportado complicaciones que pueden ser potencialmente mortales, siendo las arritmias ventriculares las más frecuentes. La ruptura cardíaca es una complicación rara, pero fatal. Se presenta el caso de un masculino de 68 años con un infarto inferior sin estrategia de reperusión, el cual fue sometido a un ecocardiograma de estrés con dobutamina a los seis días del infarto. Durante la recuperación inicial el paciente presenta ruptura cardíaca por presencia de derrame pericárdico de aspecto hemático y disociación electro mecánica. Se realizó pericardiocentesis de urgencia, finalmente falleciendo el paciente. En la literatura se ha reportado el infarto inferior reciente y una zona disinéctica como las características de alto riesgo para presentarse. La selección adecuada del paciente, un ecocardiograma basal sin características de riesgo para ruptura y el tiempo de realización del estudio posterior al infarto puede disminuir la incidencia de esta complicación.

INTRODUCTION

The dobutamine stress echocardiogram is a widely used study in the diagnosis of coronary artery disease and myocardial viability. It is considered safe, however serious life-threatening complications have been reported, such as cardiac rupture, myocardial infarction, ventricular arrhythmias, asystole, cerebrovascular accident, supraventricular

tachycardia, symptomatic bradycardia, coronary spasm¹. We present the case of a patient who suffered a cardiac rupture during dobutamine stress echocardiography in the stratification after an acute myocardial infarction.

CASE PRESENTATION

A 68-year-old man with a history of chronic smoking, systemic arterial hypertension

* Cardiologist
Echocardiographer
Internal Medicine
Service-Cardiology.
† Medical Intern.

Mexican Institute of
Social Security Hospital
General de Zona 50
San Luis Potosí, San
Luis Potosí, México.

Received: 04/11/2020
Accepted: 30/06/2021

How to cite: Silva OJA, Mendoza RRMÁ. Cardiac rupture during dobutamine stress echocardiography as stratification after acute myocardial infarction. Cardiovasc Metab Sci. 2021; 32 (4): 179-182. <https://dx.doi.org/10.35366/102768>



and diabetes mellitus 2, the rest of the antecedents were denied. He was admitted to the emergency department due to an episode of typical angina pectoris of more than 24 hours of evolution, attending due to persistence of symptoms. The initial electrocardiogram showed Q waves in DII, DIII, AVF, V5-V6 with ST elevation 2 mm in the same leads. In his studies, CK 485 and CK MB 69 stand out, not having troponin in the hospital. A Killip Kimball I inferolateral myocardial infarction of 24 hours of evolution was considered.

Given the time of evolution, it was stabilized with optimal medical treatment (We do not

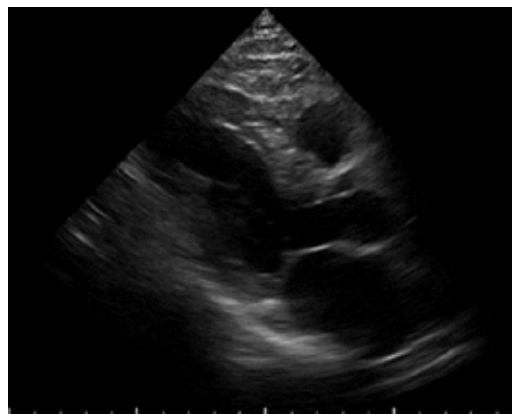

Figure 3: Long parasternal axis image.

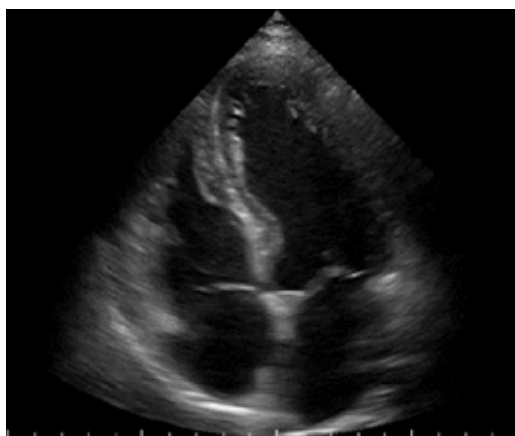

Figure 1: Apical 4-chamber image. There is no pericardial effusion or areas of thinning.

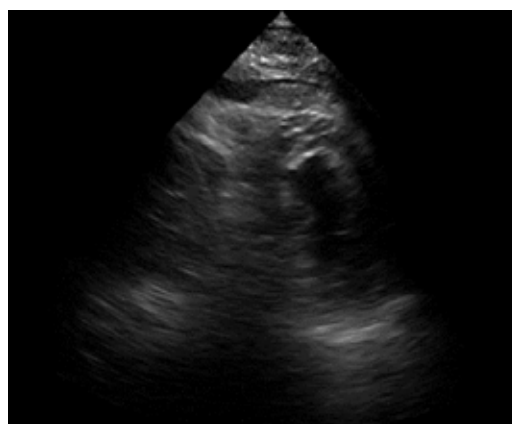

Figure 4: Short axis in the initial recovery. Minimal pericardial effusion.

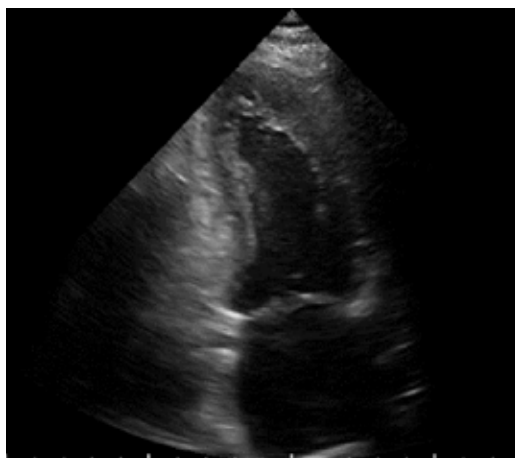

Figure 2: Apical 2-chamber image. There is no pericardial effusion or areas of thinning.

have a cardiac catheterization lab in the hospital and our tertiary referral hospital is six hours away).

A transthoracic echocardiogram was performed that showed septoapical, apical, inferior apical akinesia, no thinned cardiac segments. Left ventricular ejection fraction (LVEF) 45%, type 1 diastolic dysfunction E/A 0.6, E/e 10, normal dimensions of the right heart chambers with normal right ventricular ejection fraction at rest. Systolic pulmonary artery pressure 26 mmHg, estimated by tricuspid reverse gradient. No pericardial effusion at rest (*Figures 1 to 3*). The patient evolved to be hemodynamically stable, so a stress echocardiogram was performed to search for viability/residual ischemia on the 6th day after

admission to hospitalization. A 5-stage protocol was initiated, starting at 5 $\mu\text{g/kg/min}$, reaching 20 $\mu\text{g/kg/min}$. The patient persisted with septoapical and apical akinesia and developed an ischemic response due to developing basal and medial inferior hypokinesia. No changes were recorded in the electrocardiogram at this dose of dobutamine. Esmolol 30 mg intravenous single dose was administered at the beginning of the recovery phase and the study was terminated. In first minutes of recovery, the patient showed sudden deterioration in alertness and pulseless electrical activity. The echocardiogram showed pericardial effusion with a hematic appearance and echocardiographic data of tamponade (Figures 4 to 6). The patient presented cardiorespiratory arrest, so intravenous fluids were administered and an emergency pericardiocentesis was performed, achieving expansion of the right ventricle but with rapid formation of a new pericardial effusion. Later on, he presented asystole which did not revert to basic or advanced cardiovascular resuscitation.

DISCUSSION

The dobutamine stress echocardiogram is associated with a low rate of complications, with a mortality rate of less than 0.01%, mainly due to ventricular arrhythmias.¹ Cardiac rupture has been reported in patients

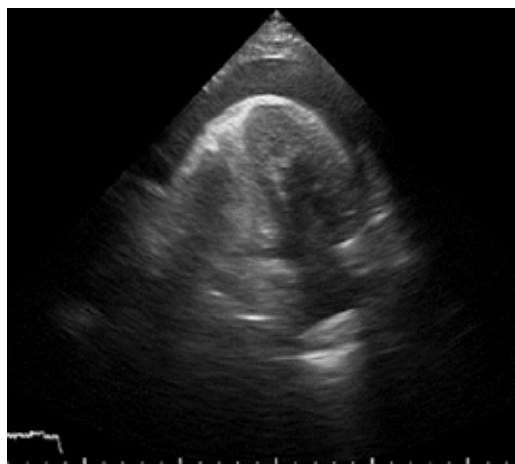

Figure 5: Apical 4-chamber image. Severe global pericardial effusion.

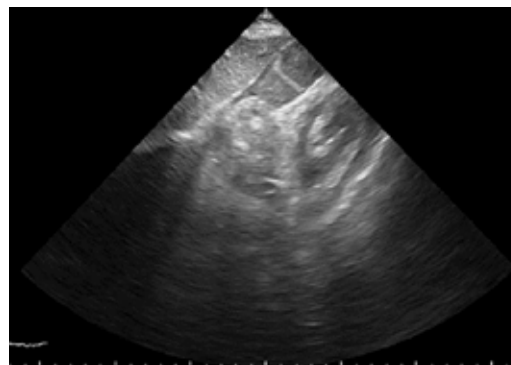

Figure 6: Subcostal window. Severe pericardial effusion with a hematic appearance that collapses right cavities.

with akinesia or inferior dyskinesia, as result of a recent inferior infarction within 4-12 days. There are reports of cases in which the patient develops sudden chest pain and loss of consciousness accompanied by pulseless electrical activity due to electromechanical dissociation.²⁻⁵ In most of the reported cases, the result is fatal. Inotropic stimulation of necrotic and thinned tissue can increase wall stress and result in rupture at the site of least resistance.⁶ It has been reported of cases where stimulation at low doses (10 $\mu\text{g/kg/min}$) produces a powerful inotropic stimulation that causes myocardial rupture, observing that the infarction of the inferior wall is more susceptible to rupture.^{3,4} In this case, the baseline study did not find thinned segments, pericardial effusion or any echocardiographic data compatible with cardiac rupture.⁷

The characteristics found coincide with what has been reported in the literature, where it has been carried out in the early stratification of the infarction and with cardiac rupture at low doses of dobutamine, with the difference that occurred in the early recovery immediately after the suspension of dobutamine and administration of esmolol.

CONCLUSIONS

Excluding ventricular tachycardia, the occurrence of complications during stress echo that can be life threatening is 1 in 1,573. Cardiac rupture during stress echo is a fatal complication, fortunately extremely rare.

Recent inferior infarction and a dyskinetic zone have been reported in the literature as high-risk characteristics to present.

Proper selection of the patient, a baseline echocardiogram without risk characteristics for rupture, and the time to perform the study after the infarction can reduce the incidence of this complication.

REFERENCES

1. Picano E, Mathias W, Pingitore A, Bigi R, Previtali M. Safety and tolerability of dobutamine-atropine stress echocardiography: a prospective, multicentre study. *Lancet*. 1994; 334: 1190-1192.
2. Orlandini AD, Tuero EI, Díaz R, Vilamajo OA, Paolasso EA. Acute cardiac rupture during dobutamine-atropine echocardiography stress test. *J Am Soc Echocardiogr*. 2000; 13: 152-153.
3. Serra V, Zamorano J, Moreno R et al. Left ventricular free wall rupture during dobutamine stress echocardiography. *Rev Esp Cardiol*. 2002; 55 (3): 312-314.
4. Daniels CJ, Orsinelli DA. Cardiac rupture with dobutamine stress echocardiography. *J Am Soc Echocardiogr*. 1997; 10 (9): 979-981.
5. Reichenhofer B, Squarcini G, Picano E. Cardiac rupture during dobutamine stress test. *Ann Int Med*. 1998; 128: 605.
6. Geilense M, Boudewijn K, Nemes A et al. Incidence, pathophysiology and treatment of complications during dobutamine-atropine stress echocardiography. *Circulation*. 2010; 121: 1756-1767.
7. López-Sendón J, González A, López de Sá E et al. Diagnosis of subacute ventricular wall rupture after acute myocardial infarction: sensitivity and specificity of clinical, hemodynamic and echocardiographic criteria. *J Am Coll Cardiol*. 1992; 19: 1145-1153.

Funding/support: No financial support was received for this study.

Conflict of interest: The authors declare no conflict of interest.

Correspondence:

Josué Alejandro Silva Ortiz, MD

E-mail: silva_josue@hotmail.com