



Synchronous Unicentric Castleman Disease and Inflammatory Hepatocellular Adenoma: a Case Report

Claudio De Vito,^{*,**,*} Thomas Papathomas G.,^{***,*}
Federica Pedica,[§] Pauline Kane,^{*} Ali Amir,^{*} Nigel Heaton,^{*} Alberto Quaglia^{*}

^{*} Institute of Liver Studies, King's College Hospital, London, UK.

^{**} Division of Clinical Pathology, Geneva University Hospitals, Geneva, Switzerland.

Institute of Metabolism and Systems Research, University of Birmingham, UK.

^{***} Department of Histopathology, King's College Hospital, London, UK.

^{****} Pathology Unit, San Raffaele Scientific Institute, Milano, Italy.

◆ Equal Contribution.

ABSTRACT

Systemic symptoms such as fever and fatigue are non-specific manifestations spanning from inflammation to neoplasia. Here we report the case of a 34 year-old man who presented with systemic symptoms for four months. CT-scan and MRI revealed a 3.4 cm arterialized hepatic lesion and a 7 cm paraduodenal mass. Surgical resection of both lesions and histological examination revealed an inflammatory hepatocellular adenoma and a unicentric plasma cell type of Castleman disease. Moreover, a diffuse AA amyloid deposition in the liver was observed. Resection of both lesions was associated with an improvement of the symptoms. To our knowledge, this is the first report of a synchronous presentation of a unicentric plasma cell type of Castleman disease, inflammatory hepatocellular adenoma and AA amyloidosis.

Key words. Hepatocellular adenoma. Unicentric plasma cell type Castleman disease. Amyloidosis. Systemic symptoms. Interleukin-6.

CLINICAL HISTORY

A 34 year-old male presented with a four months history of systemic symptoms including anorexia, night sweating, fever and fatigue. Laboratory evaluation showed low haemoglobin (104 g/L), high platelets ($691 \times 10^9/L$), increased alkaline phosphatase (211 IU/L) and gamma-glutamyl transferase (92 IU/L) associated to low albumin (27 g/L) in addition to high serum levels of C reactive protein (CRP) (162.9 mg/L). HIV status was negative. CT and MRI scans revealed two lesions: a 3.4 cm, well-circumscribed, arterialised mass in the inferior part of the right liver arising in a background of hepatomegaly and a paraduodenal mass measuring 7 cm in maximum dimension (Figure 1).

HISTOLOGICAL FINDINGS

The core needle biopsy from the liver lesion showed bland hepatocytes associated with sinusoidal dilatation, a focal lymphocytic infiltrate and unpaired arteries. Bile ductule-like structures not associated with other portal vascular structures were also present. Serum Amyloid A (SAA) showed diffuse immunostaining in hepatocytes, suggesting an inflammatory hepatocellular adenoma (i-HCA). A fine needle aspiration biopsy of the paraduodenal mass revealed only lymphocytes with no evidence of malignancy.

Hepatic segmentectomy (segment VI) was subsequently performed and histological examination revealed a proliferation of bland hepatocytes, disposed in cords;



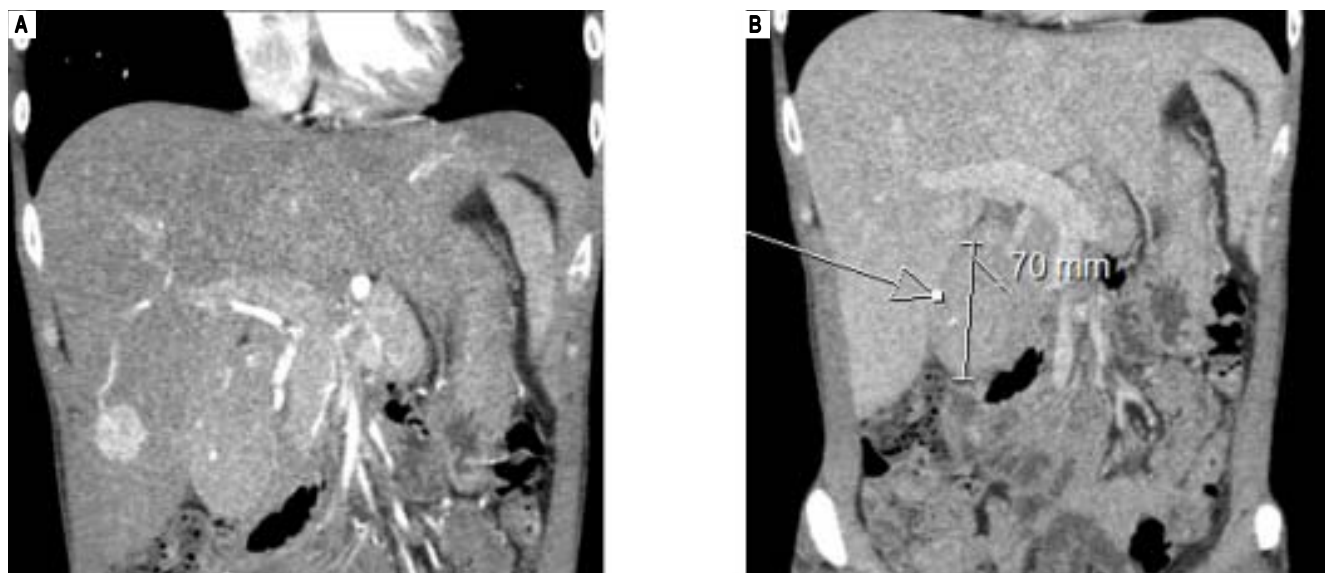

Figure 1. A. Biphase post contrast CT scan of the abdomen showing an arterialised focal liver tumour in segment 6 of the liver. B. A 7 cm paraduodenal soft tissue mass. A fleck of calcium is seen centrally within the paraduodenal mass.

occasionally several cells thick, with ectasic sinusoid-like spaces (Figure 2A). On immunohistochemical grounds, CRP showed strongly immunostaining both in tumor and perilesional liver (Figure 2B) as well as SAA (Figure 2C) and liver fatty acid binding protein-1 (not shown). Beta-catenin immunostain exhibited only membranous expression in lesional hepatocytes (Figure 2D) without any diffuse immunostaining of glutamine synthetase (Figure 2E). The overall features were consistent with an i-HCA.¹

The perilesional liver showed no significant fibrosis on Sirius red stain, and a mild and non-specific portal-tract inflammatory cell infiltrate. Plasma cells were not identified. Within the parenchymal sinusoidal space, an amorphous, eosinophilic material, was identified mainly in the centrilobular regions. On special histochemical grounds, amyloid deposition was confirmed; given the apple-green birefringence under polarized light on Congo Red stain (Figure 2F). These deposits stained for SAA and both for κ - and λ -light chains (not shown); the latter best regarded as a sign of nonspecificity.

Simultaneously to the liver resection the paraduodenal mass and a portal lymph node were removed. Both displayed similar appearances: variably-sized lymphoid follicles with germinal centers, containing tingible bodies macrophages and occasionally a hyaline material arranged in a globular pattern. This did not stain for Congo Red, while light chain-specific immunostainings were non-contributory due to heavy background staining. The germinal centers were surrounded by concentric rings of lymphocytes with sheets of polytypic plasma cells seen in the interfollicular areas (Figure 3). HHV-8 immunostain

was negative. These findings were consistent with a unicentric plasma cell type of Castleman disease (CD). The possibility of a multi-centric CD (MCD) was ruled out by a PET-scan.

Within five months after surgery, CRP decreased to within the normal ranges (from: 162.9 mg/L to < 2.0 mg/L) and the systemic symptoms improved. Last follow-up, 3 years after surgery, the patient was well with no sign of i-HCA recurrence or chronic liver disease.

DISCUSSION

I-HCA is a variant of HCA associated with systemic inflammatory conditions,^{1,2} obesity and high alcohol intake and may be associated with JAK/STAT3 pathway activation due to a mutation of the gp130 gene encoding for IL6ST (60%), Fyn-related kinase (FRK) (10%), STAT3 (5%), GNAS (5%) or JAK1 (1% of cases).³ Although the large majority of HCA develop in a non-cirrhotic liver, a recent study suggested that i-HCA could arise in a background of advanced chronic liver disease.⁴

Castleman disease is a rare lymphoproliferative disorder classified into two clinical entities (unicentric and multicentric form) and three pathological types (hyaline-vascular, plasma cell, and mixed cell type). MCD encompasses a spectrum of disorders that give rise to overlapping clinicopathological manifestations driven by proinflammatory hypercytokinaemia; Kaposi sarcoma-associated herpes virus/human herpes virus-8 (KSHV/HHV8)-related and -unrelated (idiopathic) multicentric CD forms.^{5,6} Although the current knowledge regarding the pathogenesis

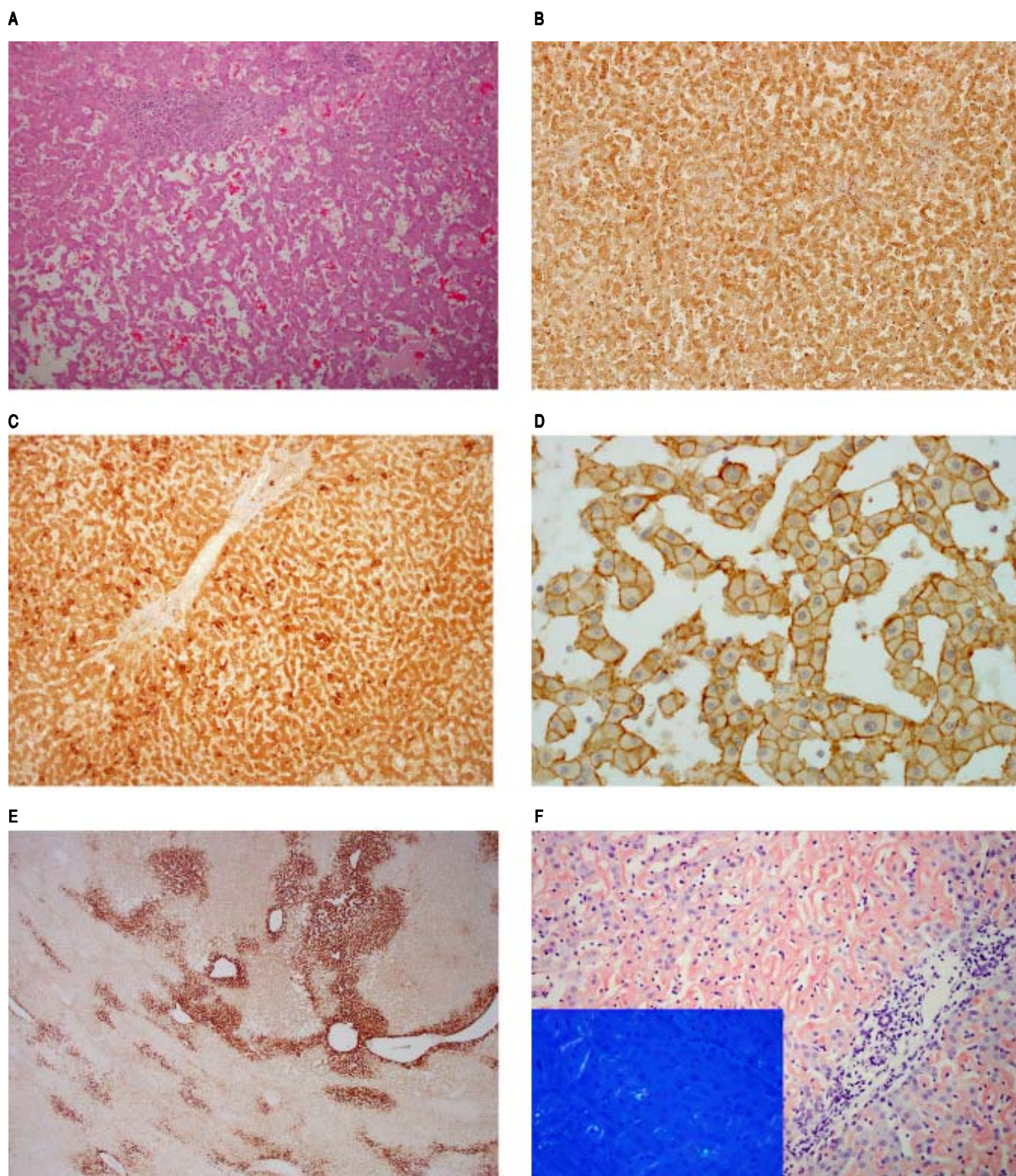

Figure 2. A. Inflammatory hepatocellular adenoma, characterized by a bland hepatocytes proliferation, with ectatic sinusoids, magnification 100x. B. CRP immunostaining, magnification 100x. C. SAA immunostaining, magnification 100x. D. B-catenin immunostaining, magnification 400x. E. Glutamine synthetase immunostaining, magnification 40x. F. Congo Red stain in the background liver. Inset shows apple-green birefringence under polarized light on Congo Red stain.

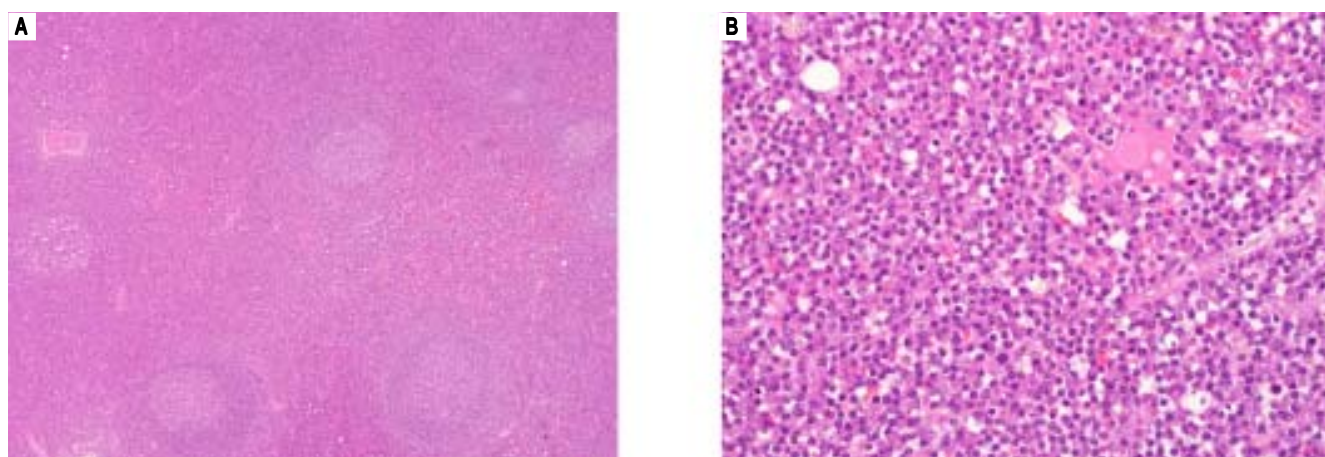

Figure 3. **A.** Variably-sized lymphoid follicles immersed within expanded interfollicular areas, magnification 40x. **B.** Parafollicular area rich in plasma cells, magnification 400x.

of lesions within the MCD spectrum is still evolving, hypercytokinaemia, often including IL-6, seems to play a pivotal role in the lymph node enlargement and characteristic histological features.⁶ Unicentric CD is further subclassified as hyaline vascular type (90%) and plasma cell type (10%). The latter appears to be almost always associated with systemic symptoms, i.e. fever, night sweats, fatigue, weight loss, splenomegaly, anemia and hypergammaglobulinemia, and abnormal laboratory findings.⁵

Amyloidosis results from the misfolding of extracellular protein and subsequent tissue deposition leading eventually to organ impairment. To date, 31 known extracellular fibril proteins are well documented in human.⁷ SAA is an acute phase protein, released by hepatocytes during inflammation under the control of several cytokines, in particular IL-6.⁸ SAA has been involved in hepatic amyloidosis; albeit observed at different frequencies ranging from 4% up to 44%.^{9,10}

More than 50 reports of amyloidosis associated with CD have been published thus far in the medical scientific literature including hepatic amyloid deposition.¹¹⁻¹⁵ Of note, Morita-Hoshi, *et al.*¹¹ reviewed 45 cases of systemic amyloidosis related to CD and showed that:

- The plasma cell type was the most common histology in patients either with unicentric or multicentric disease complicated with amyloidosis.
- Almost all cases (95%) in which the type of amyloidosis was confirmed had the AA type.
- Surgical resection of the tumor mass was effective as a therapeutic modality in the majority of cases with unicentric CD.

The association between hepatic and/or systemic amyloidosis and hepatocellular adenomas has been rarely re-

ported.¹⁶⁻¹⁹ Unfortunately, these cases were published prior to the classification of HCA,²⁰ limiting comparison with the current case. The present case highlights the synchronous manifestation of three diseases potentially related to IL-6 overproduction by CD and/or IL-6/STAT3 pathway dysfunction. Long-term chronic inflammatory syndrome, mediated by high levels of IL-6, could stimulate hepatic proliferation leading to hepatomegaly^{14,21} and/or promote tumor growth, i.e. hepatocellular carcinoma²² and i-HCA, as described herein. In particular, Chun, *et al.*²² described a unique case of synchronous presentation of retroperitoneal CD and hepatocellular carcinoma in a healthy 34-year-old man.

Proinflammatory hypercytokinaemia might contribute to the development of AA amyloidosis in some patients; given the IL-6 stimulation of hepatocytes and the resultant SAA overproduction.^{23,24} In keeping with other cases of unicentric CD,¹¹ the surgical lymph node excision was effective leading to complete remission of the systemic inflammatory state (normalized levels of CRP). Nevertheless, liver biopsy has not been performed in our case to confirm a potential decrease in amyloid deposition, as previously documented on histopathological and/or imaging grounds.^{14,25-28}

To the best of our knowledge, this is the first case of a synchronous presentation of a unicentric plasma cell variant of CD, inflammatory hepatocellular adenoma and AA amyloidosis. Whether this rare manifestation is attributed either to IL-6 secreting lymph nodes or hypercytokinaemia and/or IL-6/STAT3 pathway perturbations outside the lymph nodes⁷ remains elusive. The simultaneous resection of the enlarged lymph nodes and the inflammatory hepatocellular adenoma led to remission of the systemic inflammatory state and gradual improvement of the clinical symptoms.

ABBREVIATIONS

- **AA:** amyloid A.
- **CD:** Castleman disease.
- **CRP:** C reactive protein.
- **i-HCA:** inflammatory hepatocellular adenoma.
- **MCD:** Multicentric Castleman disease.
- **SAA:** serum amyloid A.

CONFLICT OF INTEREST

The authors declares that there is no conflict of interest regarding the publication of this article.

FINANCIAL SUPPORT

CDV is supported by the Nuovo-Soldati Foundation.

ACKNOWLEDGMENTS

The authors would like to thank Dr. S. Pomplun for her expert opinion on the lymph node pathology.

REFERENCES

1. Zucman-Rossi J, Jeannot E, Nhieu JT, Scoazec JY, Guettier C, Rebouissou S, Bacq Y, et al. Genotype-phenotype correlation in hepatocellular adenoma: new classification and relationship with HCC. *Hepatology* 2006; 43: 515-24.
2. Nault JC, Couchy G, Balabaud C, Morcrette G, Caruso S, Blanc JF, Bacq Y, et al. Molecular Classification of Hepatocellular Adenoma Associates With Risk Factors, Bleeding, and Malignant Transformation. *Gastroenterology* 2017; 152: 880-6.
3. Pilati C, Zucman-Rossi J. Mutations leading to constitutive active gp130/JAK1/STAT3 pathway. *Cytokine Growth Factor Rev* 2015; 26: 499-506.
4. Calderaro J, Nault JC, Balabaud C, Couchy G, Saint Paul MC, Azoulay D, Mehdaoui D, et al. Inflammatory hepatocellular adenomas developed in the setting of chronic liver disease and cirrhosis. *Mod Pathol* 2016; 29: 43-50.
5. Wang H-W, Pittaluga S, Jaffe ES. Multicentric Castleman disease: Where are we now? *Semin Diagn Pathol* 2016 May 16. doi: 10.1053/j.semdp.2016.05.006
6. Liu AY, Nabel CS, Finkelman BS, Ruth JR, Kurzrock R, van Rhee F, Krymskaya VP, et al. Idiopathic multicentric Castleman's disease: a systematic literature review. *Lancet Haematol* 2016; 3: e163-75.
7. Sipe JD, Benson MD, Buxbaum JN, Ikeda S-I, Merlini G, Saraiya MJM, Westermark P. Nomenclature 2014: Amyloid fibril proteins and clinical classification of the amyloidosis. *Amyloid* 2014; 21: 221-4.
8. Ganapathi MK, May LT, Schultz D, Brabenec A, Weinstein J, Sehgal PB, Kushner I. Role of interleukin-6 in regulating synthesis of C-reactive protein and serum amyloid A in human hepatoma cell lines. *Biochem Biophys Res Commun* 1988; 157: 271-7.
9. Chandan VS, Shah SS, Lam-Himlin DM, Petris GD, Mereuta OM, Dogan A, Torbenson MS, et al. Globular hepatic amyloid is highly sensitive and specific for LECT2 amyloidosis. *Am J Surg Pathol* 2015; 39: 558-64.
10. Iwata T, Hoshii Y, Kawano H, Gondo T, Takahashi M, Ishihara T, Yokota T, et al. Hepatic amyloidosis in Japan: histological and morphometric analysis based on amyloid proteins. *Hum Pathol* 1995; 26: 1148-53.
11. Morita-Hoshi Y, Tohda S, Miura O, Nara N. An autopsy case of multicentric Castleman's disease associated with interstitial nephritis and secondary AA amyloidosis. *Int J Hematol* 2008; 87: 69-74.
12. Ordi J, Grau JM, Junqué A, Nomdedeu B, Palacin A, Cardesa A. Secondary (AA) amyloidosis associated with Castleman's disease. Report of two cases and review of the literature. *Am J Clin Pathol* 1993; 100: 394-7.
13. Yamagata N, Fujio J, Hirai R, Matsumaru M, Tanimura S, Inokuchi C, Shikai T, et al. Marked hepatomegaly due to AA type amyloidosis in a case with Castleman's disease. *Int J Hematol* 2006; 84: 70-3.
14. Shimojima Y, Takei Y-I, Tazawa K-I, Gono T, Fushimi T, Matsuda M, Hoshii Y, et al. Histopathological regression of systemic AA amyloidosis after surgical treatment of a localized Castleman's disease. *Amyloid* 2006; 13: 184-6.
15. Gaduputi V, Tariq H, Badipatla K, Ihimoyan A. Systemic Reactive Amyloidosis Associated with Castleman's Disease. *Case Rep Gastroenterol* 2013; 7: 476-81.
16. Fievet P, Sevestre H, Boudjelal M, Noel LH, Kemeny F, Franco D, Delamarre J, et al. Systemic AA amyloidosis induced by liver cell adenoma. *Gut* 1990; 31: 361-3.
17. Thysell H, Ingvar C, Gustafson T, Holmin T. Systemic reactive amyloidosis caused by hepatocellular adenoma. A case report. *J Hepatol* 1986; 2: 450-7.
18. Shibasaki T, Matsumoto H, Watabe K, Joh K, Nakano H, Matsuda H, Gomi H, et al. A case of renal amyloidosis associated with hepatic adenoma: the pathogenetic role of tumor necrosis factor- α . *Nephron* 1997; 75: 350-3.
19. Cosme A, Horcajada JP, Vidaur F, Ojeda E, Torrado J, Arenas JL. Systemic AA amyloidosis induced by oral contraceptive-associated hepatocellular adenoma: a 13-year follow up. *Liver* 1995; 15: 164-7.
20. Bioulac-Sage P, Rebouissou S, Thomas C, Blanc J-F, Saric J, Sa Cunha A, Rullier A, et al. Hepatocellular adenoma subtype classification using molecular markers and immunohistochemistry. *Hepatology* 2007; 46: 740-8.
21. Lachmann HJ, Gilbertson JA, Gillmore JD, Hawkins PN, Pepys MB. Unicentric Castleman's disease complicated by systemic AA amyloidosis: a curable disease. *QJM* 2002; 95: 211-8.
22. Chun YS, Calderaro J, Zucman-Rossi J. Synchronous hepatocellular carcinoma and Castleman's disease: the role of the interleukin-6-signaling pathway. *Hepatology* 2012; 56: 392-3.
23. Solomon A, Weiss DT, Schell M, Hrnica R, Murphy CL, Wall J, McGavin MD, et al. Transgenic mouse model of AA amyloidosis. *Am J Pathol* 1999; 154: 1267-72.
24. Hagihara K, Nishikawa T, Isobe T, Song J, Sugamata Y, Yoshizaki K. IL-6 plays a critical role in the synergistic induction of human serum amyloid A (SAA) gene when stimulated with proinflammatory cytokines as analyzed with an SAA isoform real-time quantitative RT-PCR assay system. *Biochem Biophys Res Commun* 2004; 314: 363-9.
25. Androulaki A, Giaslakitios K, Giakoumi X, Aessopos A, Lazaris AC. Localized Castleman's disease associated with systemic AA amyloidosis. Regression of amyloid deposits after tumor removal. *Ann Hematol* 2007; 86: 55-7.
26. Perfetti V, Bellotti V, Maggi A, Arbustini E, De Benedetti F, Paulli M, Marinone MG, et al. Reversal of nephrotic syndrome due to reactive amyloidosis (AA-type) after excision of localized Castleman's disease. *Am J Hematol* 1994; 46: 189-93.

27. Keven K, Nergizoğlu G, Ateş K, Erekuş S, Orhan D, Ertürk S, Tulunay O, et al. Remission of nephrotic syndrome after removal of localized Castleman's disease. *Am J Kidney Dis* 2000; 35: 1207-11.
28. Paydas S, Gonlusen G, Saglikler Y. Regression of nephrotic syndrome with colchicine therapy secondary to amyloidosis with associated Castleman's disease. *Nephron* 1995; 71: 463-4.

Correspondence and reprint request:

Claudio De Vito, M.D.

Service de Pathologie Clinique, Geneva University Hospital,
Rue Michel Servet 1, 1206 Geneva, Switzerland.

Tel. +41 (0)79 5533340.

E-mail: claudio.devito@hcuge.ch