Carta al editor

Septic embolism by Candida albicans

Embolismo séptico por Candida albicans

Cristiano Claudino Oliveira^{1,2} https://orcid.org/0000-0001-6682-5230

Viviane Hellmeister Camolese^{2*} https://orcid.org/0000-0001-9256-6033

Mariangela Esther Alencar Marques² https://orcid.org/0000-0001-6947-5627

¹São Luiz/D'Or Hospital, Department of Pathology. *São Paulo*, Brazil.

²São Paulo State University, Botucatu School of Medicine, Department of Pathology. São Paulo, Brazil.

*Corresponding author: cristiano_c_oliveira@hotmail.com

Received: 27/08/2020

Accepted: 21/10/2020

Dear editors:

Septic pulmonary embolism (SPE) is rare and represents a real diagnostic challenge regarding the etiology of the process. (1) SPE is defined by the pulmonary involvement added to the microbiological culture positive for the etiologic agent. (2,3) The images presented are of a newborn who, on the 43rd postoperative day for correction of gastroschisis, and on his 9th postoperative day for correction of intestinal volvulus, developed sepsis with sudden dyspnea after central venous



catheter replacement. The newborn clinical context developed after the surgical procedure, having a close relationship between the intervention and its infectious condition. The patient died and the autopsy found lungs with edema, hemorrhage, areas of infarction and emboli containing fungal structures in the form of hyphae and yeast (Fig. 1, A, B, C y D).

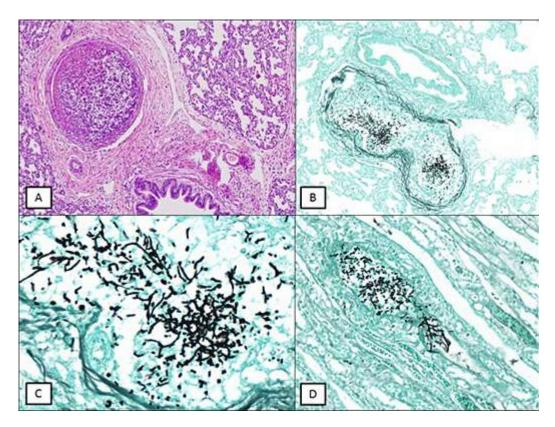

A (200x, H&E): lung histological section with an infectious embolus composed of fibrin and inflammatory cells. B (200x, Grocott-Gomori) and C (400x, Grocott-Gomori): highlighted the structures of hyphae and yeasts, compatible with fungal disease; D (200x, Grocott-Gomori): the same structures in kidney.

Fig. - Histological sections of tissues collected during autopsy.

Morphological aspects represented the diagnosis of *Candida* sp. The same structures were found in vessels of kidney. There are other species besides *C. albicans*, but morphologically all have a similar aspect: yeasts, thin hyphae and pseudo-hyphae at obtuse angles, unlike *Aspergillus* sp., in which hyphae are thick and at acute angles. *Aspergillus* sp. is the main differential etiological diagnosis. This type of fungus has the characteristic of invading organs as observed in this case. Although the definitive diagnosis depends on the microbiological culture, histochemical stains help a lot in the characterization, such as the Grocott-



Gomori and the PAS with diastasis. Blood culture, collected in two samples, moments before death, tested positive for *Candida albicans*.

In the past, drug users and patients with endocarditis represented the main etiological groups for SPE. Currently, catheter or immunocompromised patients should also be considered. (2,3,4,5) Regarding catheters, it is important to note that the incorrect manipulation of this invasive instrumental type is the main risk factor that contributes to the establishment of septic fungemia and embolisms.

In our case, it is important to consider major surgery performed with manipulations of organs of the gastrointestinal tract, a topography where the microbiota contains C. albicans. C. albicans is the fourth leading cause of sepsis mortality in intensive care units, being the most common fungus in these infections, deserving special attention from medical assistants, especially for the other species of C and C and C and C are considered as C and C are considered as

Bibliographic references

- 1. Cook RJ, Ashton RW, Aughenbaugh GL, Ryu RH. Septic Pulmonary Embolism Presenting Features and Clinical Course of 14 Patients. CHEST. 2005;128:162-6.
- 2. Ye R, Zhao L, Wang C, Wu X, Yan H. Clinical characteristics of septic pulmonary embolism in adults: a systematic review. Respir Med. 2014;108(1):1-8.
- 3. Chou DW, Wu SL, Chung KM, Han SC, Cheung BM. Septic Pulmonary Embolism Requiring Critical Care: Clinicoradiological Spectrum, Causative Pathogens and Outcomes. BM Clinics (Sao Paulo). 2016;71(10):562-9.
- 4. Nacea HL, Hornc D, Neofytos D. Epidemiology and outcome of multiple-species candidemia at a tertiary care center between 2004 and 2007. Diag Microbiol Infect Dis. 2009;64:289-94.
- 5. Neu N, Malik M, Lunding A, Whittier S, Alba L, Kubin C, et al. Epidemiology of Candidemia at a Children's Hospital, 2002 to 2006. Pediatr Infect Dis J. 2009;28:806-9.